

Endoscopic Resection of the Oesophagus and Oesophagogastric Junction Histopathology Reporting Guide



Family/Last name Date of birth

Given name(s)

Patient identifiers Date of request Accession/Laboratory number

Elements in **black text** are **CORE**. Elements in **grey text** are **NON-CORE**. SCOPE OF THIS DATASET
 indicates multi-select values indicates single select values

CLINICAL INFORMATION (select all that apply) (Note 1)

- Information not provided
- Relevant biopsy results, *specify*
- Previous diagnosis and treatment for oesophageal cancer, *specify*
- Endoscopic location of the tumour, *specify levels (upper/middle/lower)*
- Clinical staging, *specify level of involvement*
- History of gastroesophageal reflux and/or Barrett oesophagus
- Other (e.g., previous history of cancer), *specify*

ENDOSCOPIC PROCEDURE (Note 2)

- Not specified
- Endoscopic mucosal resection (EMR)
- Endoscopic submucosal dissection (ESD)
- Other, *specify*

SPECIMEN DIMENSIONS (Note 3)

(Record per specimen)

x x

x x

- Cannot be assessed, *specify*

MACROSCOPIC APPEARANCE (Note 4)

- No macroscopically detectable lesion
- Polypoid
 - 0-Ip (protruded, pedunculated)
 - 0-Is (protruded, sessile; >2.5 mm above baseline)
- Non-polypoid
 - 0-IIa (superficial, elevated; <2.5 mm above baseline)
 - 0-IIb (flat)
 - 0-IIc (superficial shallow, depressed)
 - 0-III (excavated/ulcerated)

TUMOUR FOCALITY^a (Note 5)

- Unifocal
- Multifocal, *specify number of tumours in specimen*
- Cannot be assessed, *specify*

^a If multiple primary tumours are present, separate datasets should be used to record this and all following elements for each primary tumour.

TUMOUR SITE (select all that apply) (Note 6)

- Not specified
 - Cervical (proximal) oesophagus
 - Upper thoracic oesophagus
 - Middle thoracic oesophagus
 - Lower thoracic (distal) oesophagus
 - Oesophagogastric junction (OGJ) with tumour epicentre ≤20 mm into the proximal stomach
 - Other, *specify*
- Distance from epicentre/midpoint of tumour to OGJ

TUMOUR DIMENSIONS (Note 7)

- Maximum tumour dimension
- Additional dimensions x
- No macroscopically visible tumour
 - Cannot be assessed, *specify*

BARRETT MUCOSA (Note 8)

- Not identified
 Present

HISTOLOGICAL TUMOUR TYPE (Note 9)

(Value list based on the World Health Organization Classification of Tumours of the Digestive System, 5th Edition (2019))

- Cannot be assessed
 Oesophageal glandular dysplasia, low grade
 Oesophageal glandular dysplasia, high grade
 Oesophageal squamous dysplasia, low grade
 Oesophageal squamous dysplasia, high grade
 Squamous cell carcinoma
 Conventional
 Verrucous
 Spindle cell carcinoma
 Basaloid squamous cell carcinoma
 Adenocarcinoma
 Tubular
 Papillary
 Mucinous
 Poorly cohesive carcinoma
 Signet ring
 Non-signet ring
 Mucoepidermoid
 Adenosquamous carcinoma
 Adenoid cystic carcinoma
 Undifferentiated carcinoma
 Neuroendocrine neoplasms^b
 Neuroendocrine carcinoma
 Small cell
 Large cell
 Mixed neuroendocrine-non-neuroendocrine neoplasm (MiNEN)
 Other, specify

^b Neuroendocrine tumours are not covered in this dataset.

DYSPLASIA (Note 10)

- Not applicable
 Cannot be assessed
 Not identified
 Present

Type

- Squamous
 Columnar/Barrett

Grade

- Low grade
 High grade
 Cannot be assessed, specify

HISTOLOGICAL TUMOUR GRADE (Note 11)

(Applicable to squamous cell carcinoma and adenocarcinoma)

- GX: Cannot be assessed
 Grade 1 (G1): Well differentiated
 Grade 2 (G2): Moderately differentiated
 Grade 3 (G3): Poorly differentiated

TISSUE LAYERS PRESENT (select all that apply) (Note 12)

- Cannot be assessed
 Mucosa
 Glandular
 Squamous
 Mixed glandular and squamous
 Muscularis mucosae
 Deep muscularis mucosae
 Superficial muscularis mucosae
 Submucosa
 Muscularis propria

EXTENT OF INVASION (Note 13)

- Cannot be assessed
 No evidence of primary tumour
 Dysplasia
 Invasion into the lamina propria
 Depth of invasion^c mm
 Invasion into the muscularis mucosae
 Invasion into the submucosa
 Depth of invasion^d mm
 Invasion into the muscularis propria

^c Measurement from the lamina propria of the epithelial cells.

^d Measurement from lower border of muscularis mucosae.

LYMPHOVASCULAR INVASION (Note 14)

- Not identified
 Present (select all that apply)
 Small vessel (lymphatic, capillary or venular), specify the type of vessel, if possible

 Large vessel (venous)

PERINEURAL INVASION (Note 15)

- Not identified
 Present

MARGIN STATUS (Note 16)**Invasive carcinoma** Cannot be assessed Not involved

Distance of tumour from closest margin

mm

Specify closest margin, if possible

 Involved (select all that apply) Deep Lateral**Dysplasia** Cannot be assessed Not involved

Distance of dysplasia from closest margin

mm

Specify closest margin, if possible

 Involved Squamous Low grade High grade Columnar/Barrett Low grade High grade**COEXISTENT PATHOLOGY** (select all that apply) (Note 17) None identified Synchronous carcinoma(s), specify Other, specify**ANCILLARY STUDIES** (Note 18)**For neuroendocrine neoplasms only** Not applicable Neuroendocrine markers (chromogranin A, synaptophysin, other), specify test(s) performed and result(s) if available
AND

Ki-67 proliferation index

%

 Cannot be assessed Not performed**Other oesophageal carcinomas** Not performed Performed, specify test(s) and result(s)
PATHOLOGICAL STAGING (UICC TNM 9th edition)^e (Note 19)
(Applicable to specimens with sufficient tissue layers present)**TNM Descriptors** (only if applicable) No adjuvant therapy y - post-therapy**Primary tumour (pT)** TX^f Primary tumour cannot be assessed Tis Carcinoma in situ/high grade dysplasia T1 Tumour invades lamina propria, muscularis mucosae, or submucosa T1a Tumour invades lamina propria or muscularis mucosae T1b Tumour invades submucosa T2 Tumour invades muscularis propria

^e Reproduced with permission. Source: UICC TNM Classification of Malignant Tumours, 9th Edition, eds by James Brierley, Meredith Giuliani, Brian O'Sullivan, Brian Rous, Elizabeth Van Eycken. 2025, Publisher Wiley (incorporating errata published 12th October 2025).

^f TX should be used only if absolutely necessary.

Definitions

CORE elements

CORE elements are those which are essential for the clinical management, staging or prognosis of the cancer. These elements will either have evidentiary support at Level III-2 or above (based on prognostic factors in the National Health and Medical Research Council (NHMRC) levels of evidence¹). In rare circumstances, where level III-2 evidence is not available an element may be made a CORE element where there is unanimous agreement by the Dataset Authoring Committee (DAC). An appropriate staging system, e.g., Pathological TNM staging, would normally be included as a CORE element.

Molecular and immunohistochemical testing is a growing feature of cancer reporting. However, in many parts of the world this type of testing is limited by the available resources. In order to encourage the global adoption of ancillary tests for patient benefit, International Collaboration on Cancer Reporting (ICCR) includes the most relevant ancillary testing in ICCR Datasets as CORE elements, especially when they are necessary for the diagnosis. Where the technical capability does not yet exist, laboratories may consider temporarily using these data elements as NON-CORE items.

The summation of all CORE elements is considered to be the minimum reporting standard for a specific cancer.

NON-CORE elements

NON-CORE elements are those which are unanimously agreed should be included in the dataset but are not supported by level III-2 evidence. These elements may be clinically important and recommended as good practice but are not yet validated or regularly used in patient management.

Key information other than that which is essential for clinical management, staging or prognosis of the cancer such as macroscopic observations and interpretation, which are fundamental to the histological diagnosis and conclusion e.g., macroscopic tumour details, may be included as either CORE or NON-CORE elements by consensus of the DAC.

  [Back](#)

Scope

The dataset has been developed for the pathology reporting of endoscopic resection (ER) of pre-malignant and malignant lesions of the oesophagus and oesophagogastric junction (OGJ). Surgically resected specimens are covered in a separate ICCR dataset.²

Neuroendocrine carcinomas (NEC) and mixed neuroendocrine-non-neuroendocrine neoplasms (MiNEN) of the oesophagus are included.

Neuroendocrine tumours (NET), non-epithelial malignancies such as melanoma, and secondary tumours are excluded from this dataset.

The authors of this dataset can be accessed [here](#).

  [Back](#)

Note 1 – Clinical information (Non-core)

Clinical information should ideally be provided by the clinician on the endoscopy report or the pathology request form. Pathologists may also search for additional information from previous pathology reports.

Relevant biopsy results include the presence of carcinoma, dysplasia (intraepithelial neoplasia) and Barrett metaplasia.

Endoscopic location and information regarding the location of the tumour from the clinician is an important guide to the actual anatomical location and thus the staging of the tumour. In addition, the depth of the invasion of early oesophageal cancer can be predicted with some accuracy by endoscopic appearance.³

Multiple tumours can occur in the oesophagus and especially in patients with a previous history of cancer, e.g., carcinoma of the hypopharynx.

↑ Back

Note 2 – Endoscopic procedure (Core)

Endoscopic resection (ER) is indicated in many early oesophageal cancers. Generally, ER for oesophageal cancer is limited to dysplasia and superficial mucosal cancers, whereas surgery is recommended for those with deep mucosal or submucosal invasion.

Endoscopic mucosal resection (EMR) is usually undertaken for mucosal lesions.⁴ The complication rate for perforation for EMR is less than 2%.⁴

Endoscopic submucosal dissection (ESD) involves dissecting the submucosa to remove a larger oesophageal cancer and is technically more challenging. It allows for resection of lesions of much larger size but with higher complication rate.^{5,6}

On pathological examination of a biopsy of early cancer, the presence of lymphovascular invasion, submucosal invasion, and poor tumour differentiation favour surgical treatment.⁷

↑ Back

Note 3 – Specimen dimensions (Core)

When the specimens are received piecemeal, they should be reconstructed for measurement purposes, if possible. The ICCR Oesophagus Endoscopic Resection DAC recommended that the reporting of specimen dimensions should be a core element.

↑ Back

Note 4 – Macroscopic appearance (Non-core)

There is no evidence that macroscopic appearance has prognostic value in oesophageal cancer. However, the macroscopic appearance of the lesion, such as having an ulcerative appearance, could indicate the potential for a more advanced lesion.

The pathologist could also refer to the endoscopic appearance, if available, to compare the morphology (Figures 1 and 2).

An intramucosal cancer generally has a flat appearance (Paris Classification 0-IIa, 0-IIb,). By contrast, a submucosally invasive cancer often has an excavated appearance (Paris Classification 0-IIc, 0-III) and sometimes polypoid morphology (Paris Classification 0-I).⁸

In squamous cell carcinoma of the oesophagus, classification of surface vessels and intrapapillary capillary loops by endoscopic appearance also allows for accurate assessment of invasion depth.^{9,10}

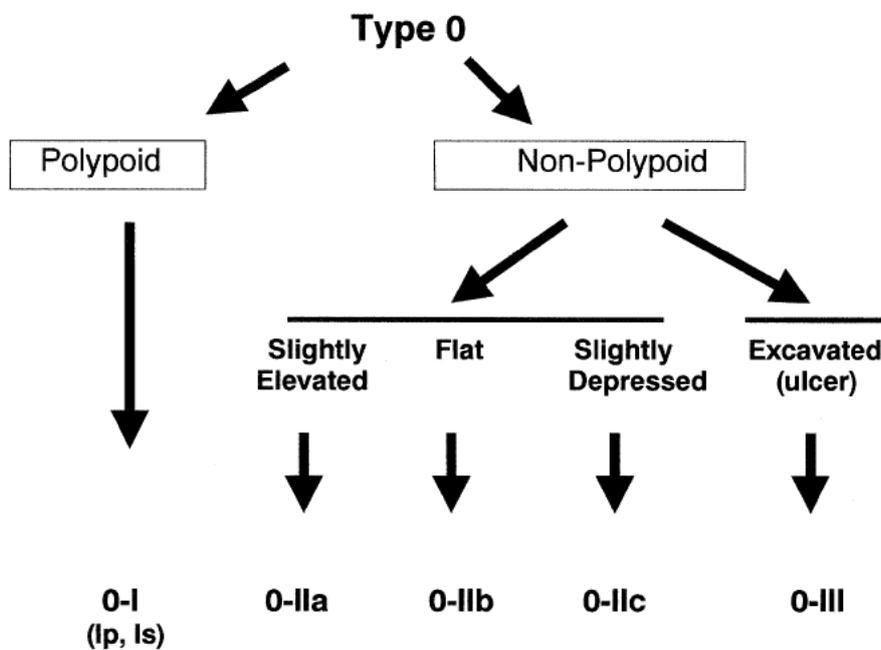

Figure 1: Neoplastic lesions with ‘superficial’ morphology. Reproduced with permission from Paris workshop participants (2003). The Paris endoscopic classification of superficial neoplastic lesions: oesophagus, stomach, and colon: November 30 to December 1, 2002. *Gastrointest Endosc* 58(6 Suppl):S3-43.⁸

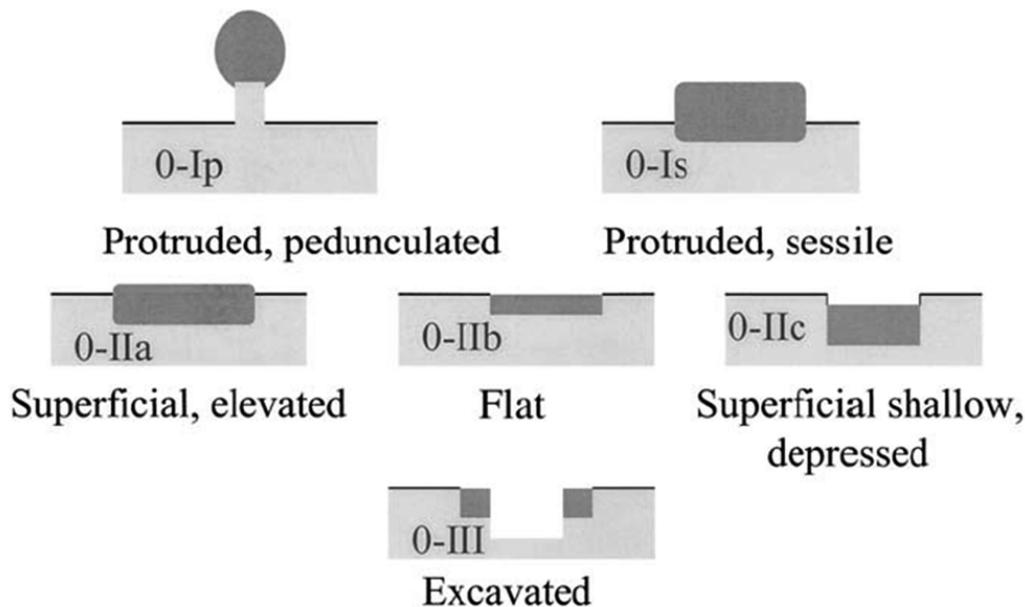

Figure 2: Schematic representation of the major variants of type 0 neoplastic lesions of the digestive tract: polypoid (Ip and Is), non-polypoid (IIa, IIb, and IIc), non-polypoid and excavated (III). Terminology as proposed in a consensus macroscopic description of superficial neoplastic lesions. Reproduced with permission from Paris workshop participants (2003). The Paris endoscopic classification of superficial neoplastic lesions: oesophagus, stomach, and colon: November 30 to December 1, 2002. *Gastrointest Endosc* 58(6 Suppl):S3-43.⁸

↑ Back

Note 5 – Tumour focality (Core)

Multifocal oesophageal carcinomas should be documented. If there are synchronous primary lesions (i.e., two or more individual tumours), separate datasets should be used to record the tumour site and all following elements for each primary tumour.

↑ Back

Note 6 – Tumour site (Core and Non-core)

The location of the tumour is important for staging of oesophageal cancer.¹¹

The location of a tumour is based on endoscopic examination and landmarks. Therefore, clinical information provided by surgeon or endoscopist is critical.

The anatomical subdivisions of the oesophagus are outlined below and in Figure 3:^{11,12}

- The cervical oesophagus begins at the hypopharynx and extends to the thoracic inlet (at the level of the sternal notch); 150 to <200 millimetres (mm) from the incisors.
- Upper thoracic oesophagus extends from the thoracic inlet to the lower border of the azygos vein; 200 to <250 mm from the incisors.

- Middle thoracic oesophagus extends from the lower border of the azygos vein to the lower border of the inferior pulmonary vein; 250 to <300 mm from the incisors.
- Lower thoracic (distal) oesophagus extends from the lower border of the inferior pulmonary vein to the stomach, including the abdominal oesophagus; 300-400 mm from the incisors.
- Upper oesophagus is equal to cervical oesophagus and upper thoracic oesophagus.
- Middle oesophagus is equal to middle thoracic oesophagus.
- Lower oesophagus is equal to lower thoracic oesophagus or distal oesophagus.

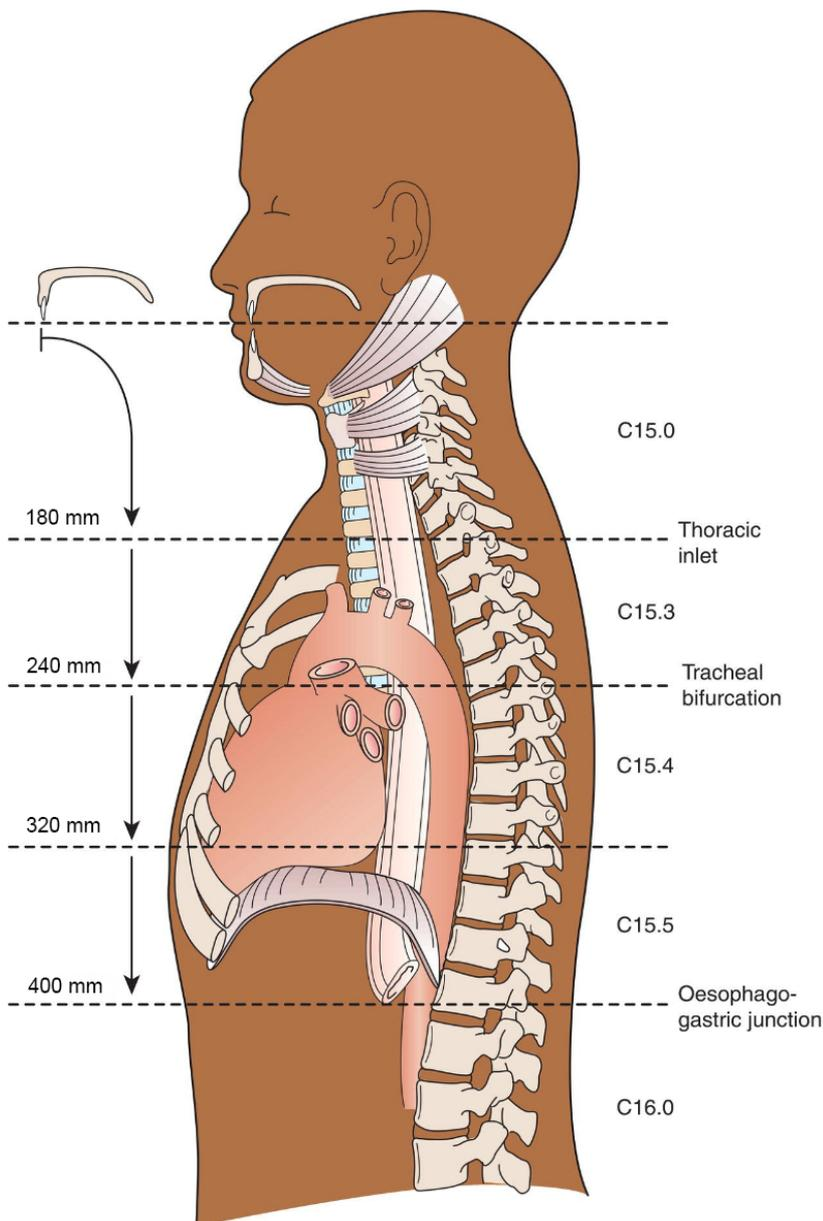

Figure 3: Anatomic subsites of the oesophagus. Modified with permission of the Union for International Cancer Control (UICC). UICC TNM Atlas 7th edition.¹³ **Cervical oesophagus (C15.0):** this commences at the lower border of the cricoid cartilage and ends at the thoracic inlet (suprasternal notch), approximately 180 mm from the upper incisor teeth. Intrathoracic oesophagus: The **upper thoracic portion (C15.3)** extending from the thoracic inlet to the level of the tracheal bifurcation, approximately 240 mm from the upper incisor teeth; The **mid-thoracic portion (C15.4)** is the proximal half of the oesophagus between the tracheal

bifurcation and the oesophagogastric junction. The lower level is approximately 320 mm from the upper incisor teeth; The **lower thoracic portion (C15.5)**, approximately 80 mm in length (includes abdominal oesophagus), is the distal half of the oesophagus between the tracheal bifurcation and the oesophagogastric junction. The lower level is approximately 400 mm from the upper incisor teeth. **Oesophagogastric junction (C16.0)**: Cancers involving the oesophagogastric junction whose epicentre is within the proximal 20 mm of the cardia (Siewert types I/II) are to be staged as oesophageal cancers. Cancers whose epicentre is more than 20 mm distal from the oesophagogastric junction will be staged using the Stomach Cancer TNM and Stage, even if the oesophagogastric junction is involved.

A description of the tumour site is ideally provided by the surgeon and should be documented by the pathologist. In addition, specific observations should be recorded by the pathologist which may help establish the exact site of origin of the tumour.

The American Joint Committee on Cancer (AJCC) and College of American Pathologists (CAP) define the OGJ as the junction of the tubular oesophagus and the stomach, irrespective of the type of epithelial lining of the oesophagus.^{11,14}

Pure anatomical classification of the tumour site of origin can be defined in several different systems. The Siewert Classification categorises OGJ cancer into Siewert type I (tumours with their epicentre located 10-50 mm above the OGJ), type II (tumour epicentre located from 10 mm above to 20 mm below the OGJ) and type III (tumour epicentre located from 20 mm - 50 mm below the OGJ).¹⁵ In the Siewert Classification, the proximal end of the gastric longitudinal mucosa folds is used as a pragmatic reference for the endoscopic cardia/OGJ (zero point).¹⁵ The current Union for International Cancer Control (UICC)¹² 9th edition/AJCC¹¹ 8th edition Cancer Staging Systems definition of gastric cancer includes those tumours involving the OGJ but with the epicentre >20 mm into the proximal stomach and cardia cancer without involvement of the OGJ.¹¹ Therefore, all Siewert type III tumours are classified as gastric cancer based on the UICC¹² 9th edition/AJCC¹¹ 8th edition Cancer Staging Systems.

The UICC¹²/AJCC¹¹ 8th edition Cancer Staging Manuals also define tumours involving the OGJ as those with a midpoint within the proximal 20 mm of the cardia/proximal stomach, and are staged as oesophageal cancers. In contrast, tumours involving the OGJ with their epicentre more than 20 mm into the cardia/proximal stomach are staged as stomach cancers, as are all cardia/proximal stomach cancers not involving the OGJ, even if within 20 mm of the OGJ.

Some proximal stomach tumours which appear to be of gastric origin, under the AJCC 8th edition Classification,¹¹ may be classified as tumours of the oesophagus and OGJ somewhat artificially and thus reported using the ICCR Carcinoma of the oesophagus dataset.² When reporting such tumours, it should be noted that the tumour may have arisen within the stomach.

  **Back**

Note 7 – Tumour dimensions (Core and Non-core)

Where possible, the pathologist should record the maximum longitudinal dimension of the tumour mass and the distance of the tumour midpoint from the OGJ in the oesophagus and in the stomach.

If no tumour is macroscopically visible, or for small tumours where the macroscopic dimensions may not be accurate, then the microscopic dimensions should be documented.

If the specimen is fragmented, measurements of the reconstructed tumour should be estimated, where possible. Otherwise, the clinical and/or radiological measurements should be used.

↑ Back

Note 8 – Barrett mucosa (Core)

The presence of Barrett mucosa points to the aetiology of the adenocarcinoma and helps to differentiate the origin of the lesion, i.e., oesophageal versus gastric. The definition of Barrett mucosa varies between countries. In many regions, the presence of goblet cells is required for a diagnosis of Barrett mucosa.

↑ Back

Note 9 – Histological tumour type (Core)

Pathological staging is different for the two major groups of oesophageal carcinomas, adenocarcinoma and squamous cell carcinoma.^{11,16} It is important to refer to the current World Health Organization (WHO) Classification of Tumours of the Digestive System, 5th edition, 2019 for the different oesophageal malignant neoplasms (Table 1).¹⁷ The ICCR dataset includes the 5th edition Corrigenda, July 2024.¹⁸

Adenoid cystic carcinoma, undifferentiated carcinoma or MiNEN (the neuroendocrine component is nearly always NEC) with an adenocarcinoma component, uses the adenocarcinoma stage grouping.¹⁹ There is no definite evidence for whether the staging of adenosquamous carcinoma or mucoepidermoid carcinoma should follow that of squamous cell carcinoma or adenocarcinoma staging groups.²⁰

For adenocarcinoma, there are different histological patterns. In most instances, they could be grouped either into tubular, papillary and mucinous patterns. In rare circumstances, the tumour could be poorly cohesive and have either a signet ring or non-signet ring pattern.

Table 1: 5th edition of the World Health Organization Classification of tumours of the oesophagus.²⁰

Descriptor	ICD-O codes ^a
Benign epithelial tumours and precursors	
Squamous cell papilloma not otherwise specified (NOS)	8052/0
Squamous papillomatosis	8060/0
Oesophageal glandular dysplasia (intraepithelial neoplasia), low grade	8148/0
Oesophageal glandular dysplasia (intraepithelial neoplasia), high grade	8148/2
Oesophageal squamous intraepithelial neoplasia (dysplasia), low grade	8077/0
Oesophageal squamous intraepithelial neoplasia (dysplasia), low grade	8077/2
Malignant epithelial tumours	
Adenocarcinoma NOS	8140/3
Adenoid cystic carcinoma	8200/3
Mucoepidermoid carcinoma	8430/3
Adenosquamous carcinoma	8560/3

Descriptor	ICD-O codes ^a
Squamous cell carcinoma NOS	8070/3
Verrucous squamous cell carcinoma	8051/3
Squamous cell carcinoma, spindle cell	8074/3
Basaloid squamous cell carcinoma	8083/3
Carcinoma, undifferentiated, NOS	8020/3
Lymphoepithelioma-like carcinoma	8082/3
Neuroendocrine tumour NOS	8240/3
Neuroendocrine tumour, grade 1	8240/3
Neuroendocrine tumour, grade 2	8249/3
Neuroendocrine tumour, grade 3	8249/3
Neuroendocrine carcinoma NOS	8246/3
Large cell neuroendocrine carcinoma	8013/3
Small cell neuroendocrine carcinoma	8041/3
Mixed neuroendocrine–non-neuroendocrine neoplasm (MiNEN)	8154/3
Combined small cell–adenocarcinoma	8045/3
Combined small cell–squamous cell carcinoma	8045/3
Mixed neuroendocrine carcinoma	8244/3

^a These morphology codes are from the International Classification of Diseases for Oncology, Third Edition, second revision (ICD-O-3.2).²¹ Behaviour is coded /0 for benign tumours; /1 for unspecified, borderline, or uncertain behaviour; /2 for carcinoma in situ and grade III intraepithelial neoplasia; and /3 for malignant tumours, primary site; and /6 for malignant tumours, metastatic site. Subtype labels are indented. Incorporates all relevant changes from the 5th edition Corrigenda, July 2024.¹⁸

© World Health Organization/International Agency for Research on Cancer. Reproduced with permission.

  **Back**

Note 10 – Dysplasia (Core)

There are two types of dysplasia, squamous dysplasia and columnar/glandular (either Barrett or non-Barrett) dysplasia.

In the current WHO Classification, both squamous and Barrett dysplasia are classified using a two-tiered system, high and low grade.^{20,22} The use of the term ‘carcinoma in situ’ is not recommended.

Columnar dysplasia is mostly Barrett dysplasia. The presence of Barrett dysplasia supports the oesophageal origin of an adenocarcinoma in cancer from the OGJ.

The term Barrett dysplasia in the WHO Classification is adopted because of the aetiological link with Barrett oesophagus.²⁰ However, it is noted that rare cases of oesophageal adenocarcinoma may not arise from Barrett dysplasia. For instance, some rare adenocarcinoma of the mid oesophagus have no relationship with Barrett dysplasia.²⁰

Oesophageal columnar dysplasia is broadly divided into gastric, intestinal and mixed (hybrid) types, based on morphological and immunohistochemical features. The clinical significance of this division is yet to be determined and is not needed for routine clinical care.

Over the past decade or more, there has been an important shift from surgery towards endoscopic treatment for Barrett oesophagus in patients with high grade dysplasia.²⁰ It is currently a controversial issue whether confirmed low grade dysplasia justifies invasive management.²⁰

↑ Back

Note 11 – Histological tumour grade (Core)

Grade (differentiation) of the tumour contributes to pathological staging or pathological prognostic grouping in early stage squamous cell carcinoma or adenocarcinoma.¹¹ Grading should be based on the predominant grade present in the carcinoma, although there is insufficient evidence to support this.

The 5th edition of the WHO Classification has defined the morphological criteria for grading of adenocarcinoma and squamous cell carcinoma.²⁰

In adenocarcinoma, grade 1 is defined as adenocarcinoma with >95% of the carcinoma with well-formed glands; grade 2 is with 50% to 95% with well-formed glands; and grade 3 is <50% with glandular formation.¹⁹

In squamous cell carcinoma, grade 1 to grade 3 depends on the amount of keratin pearls, cytological atypia, mitotic activity and proportion of basaloid cells.¹⁶

Histological tumour grade applies to squamous cell carcinoma and adenocarcinoma only.

↑ Back

Note 12 – Tissue layers present (Core)

Reporting of the tissue layers present in the specimen is important, as it provides context for the assessment of extent of invasion. For example, it is not possible to assess submucosal invasion if an ER specimen consists only of the mucosa.

It is worth noting that muscularis mucosae often duplicates, and this should be considered on assessment of the tissue present and the level of invasion.

In Barrett oesophagus, in addition to the original muscularis mucosae, a second ('neo') muscularis mucosae is often formed. The original muscularis mucosae is defined as the deep muscularis mucosae, and the newly derived muscularis mucosae is defined as the superficial muscularis mucosae.

↑ Back

Note 13 – Extent of invasion (Core and Non-core)

The UICC¹² 9th edition/AJCC¹¹ 8th edition Cancer Staging Manuals divide the T stage into T1a and T1b. T1a refers to invasion into lamina propria or muscularis mucosae whereas T1b involves the submucosa. Thus, the depth of invasion, which is the T staging criteria, needs to be recorded accurately.

In addition, the extent of invasion has been associated with lymph node metastases, lymphovascular invasion and cancer recurrence. For both glandular and squamous malignancies, there are efforts to further subdivide the level of invasion. However, there is lack of multicentred studies to confirm the need of these subdivisions and to evaluate the best system to use.

The following systems are commonly employed and are provided as reference for optional use:

For adenocarcinoma and high grade Barrett dysplasia

In these malignancies, the Barrett muscularis mucosae is often duplicated (Figures 4 and 6; Table 2).^{11,23-25}

There are two systems for assessing the depth of invasion (Figure 6). One is recommended by the AJCC, as described by Westerterp et al (2005).²⁵ It divides high grade Barrett dysplasia and intramucosal carcinoma into M1 to M3. The second system, proposed by the groups of Vieth et al (2005)²³ and Stolte et al (2010),²⁶ divides the invasion into M1 to M4. The difference between the two systems is that Westerterp et al (2005)²⁵ defines M3 as invasion of the original (deep) muscularis mucosae, whereas the second system^{23,26} subdivides muscularis mucosa invasion into inner layer invasion (M3) and outer layer invasion (M4). However, the second system^{23,26} is used less often as it requires larger specimens (for example, ESD specimens) to be able to assess the division between M3 and M4.

Table 2: Intramucosal carcinoma (T1a) subclassification schemes.^{11,23-25}

Depth of invasion	Vieth et al 2005 ²³	Westerterp et al 2005 ²⁵	Kaneshiro et al 2011 ²⁴	AJCC 2017 ¹¹
None - Tis, high grade dysplasia (HGD)	HGD	m1	HGD	Tis
Tumour cells invade into lamina propria (LP) beyond the basement membrane	m1	m2	LP	T1a
Tumour cells invade inner duplicated muscularis mucosae (IMM)	m2	m2	IMM	T1a
Tumour cells in the space between the duplicated muscularis mucosae and original muscularis mucosae, i.e., between muscularis mucosae (BMM)	m3	m2	BMM	T1a
Tumour cells into outer original muscularis mucosae (OMM)	m4	m3	OMM	T1a



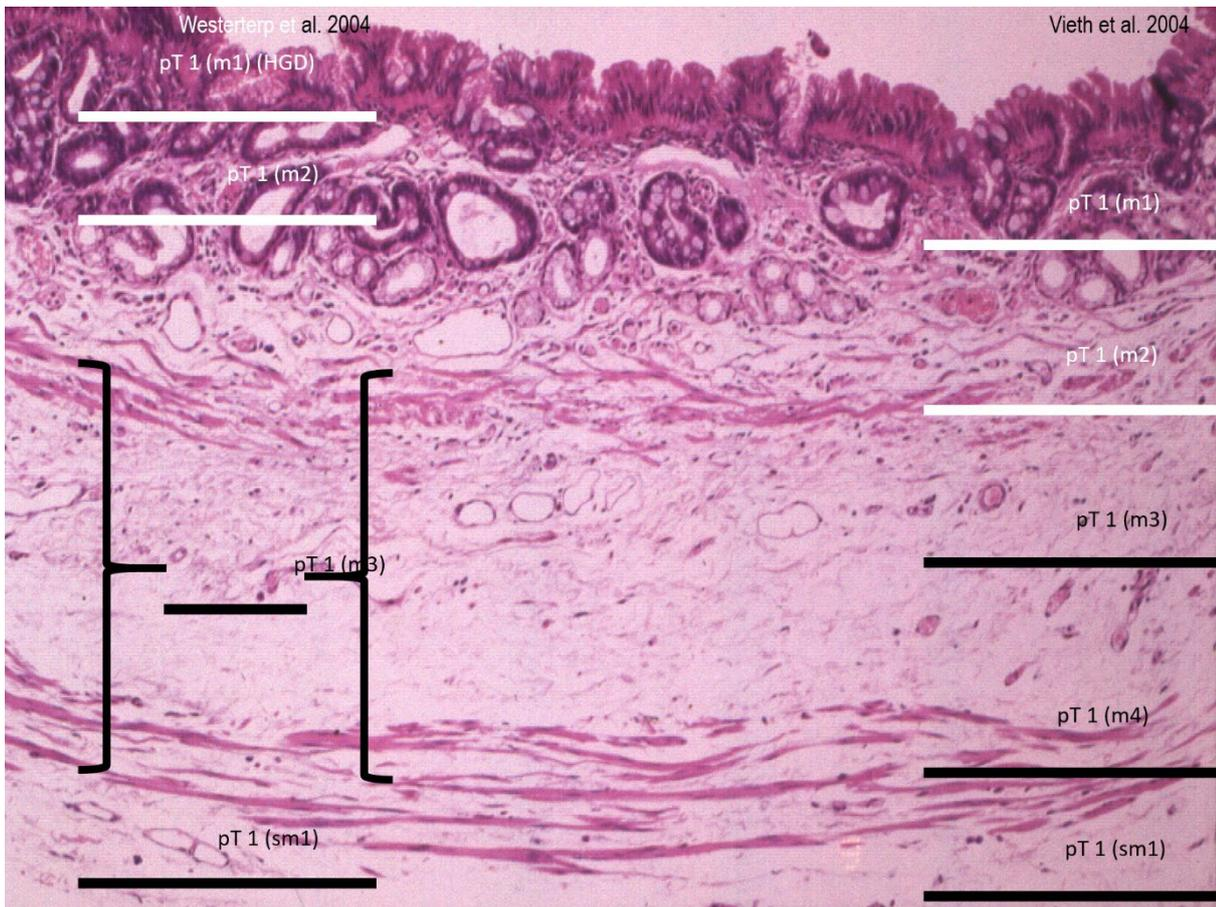

Figure 4: Subdivision of mucosal Barrett layer. Reproduced with permission from Vieth et al (2012). Barrett oesophagus. Practical issues for daily routine diagnosis. *Pathology - Research and Practice* 208(5):261-268.²⁷

For squamous cell carcinoma and high grade squamous dysplasia

For these malignancies, Japanese pathologists have proposed a sub-division of levels of invasion as follows:²⁴

- T1a-EP
- T1a-LPM
- T1a-MM
- T1b-SM1
- T1b-SM2
- T1b-SM3

pT1 of intramucosal cancer is assessed in the three stages, including pT1a-EP (epithelium), pT1a-LPM (lamina propria mucosae) and pT1a-MM (invasion into muscularis mucosae) (Figures 5 and 6). For cancer that invades the submucosa, the submucosa is divided into three levels depending on the depth of invasion under microscopic observation - the top layer, middle layer, and bottom layer - which are pSM1, pSM2, and pSM3.

In a cancer that invades beyond the muscularis mucosae of an ER case, the entire submucosal layer may not be observed. Therefore, the depth of invasion from the lower end of the muscularis mucosae should be described using measured values. The subclassification of pT1b for squamous cell carcinoma is pT1b-SM1 for cancer cell invasion up to 200 micrometres (μm) and pT1b-SM2 for cancer cell invasion exceeding 200 μm .²⁸ On the other hand, for adenocarcinoma, SM1 corresponds to infiltration into the submucosa of up to 500 μm ; SM2 for invasion exceeding 500 μm and up to 1000 μm ; whereas SM3 is for deeper than 1000 μm .²⁸

One of the rationales for this subdivision is that the risk of lymph node metastasis is shown to be related to the invasive depth for ER cases.^{29,30}

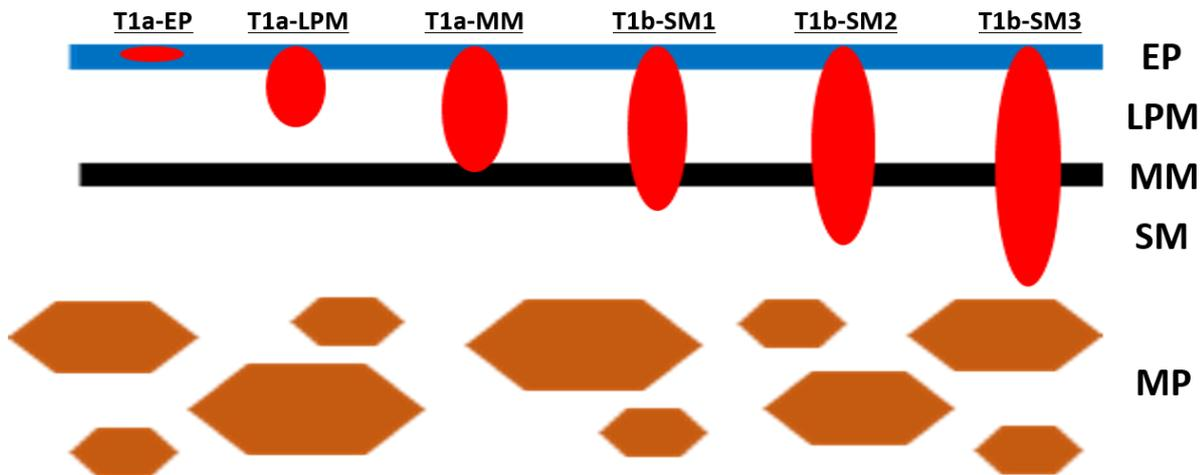

Figure 5: pT1 of intramucosal squamous cancer is assessed in the three stages: pT1-EP (epithelium), pT1a-LPM (lamina propria mucosae) and pT1a-MM (muscularis mucosae). The subclassification of pT1b is: pT1b-SM (submucosa) 1 for cancer cell invasion up to 200 μm and pT1b-SM2 for cancer cell invasion exceeding 200 μm ; MP (muscularis propria). Modified with permission from Japan Esophageal Society (2017). Japanese Classification of Esophageal Cancer, 11th Edition: Part I. *Esophagus* 14:1–36.³¹ Copyright © The Author(s) 2016. Open Access - This content is distributed under the terms of the Creative Commons Attribution 4.0 International License (<http://creativecommons.org/licenses/by/4.0/>)

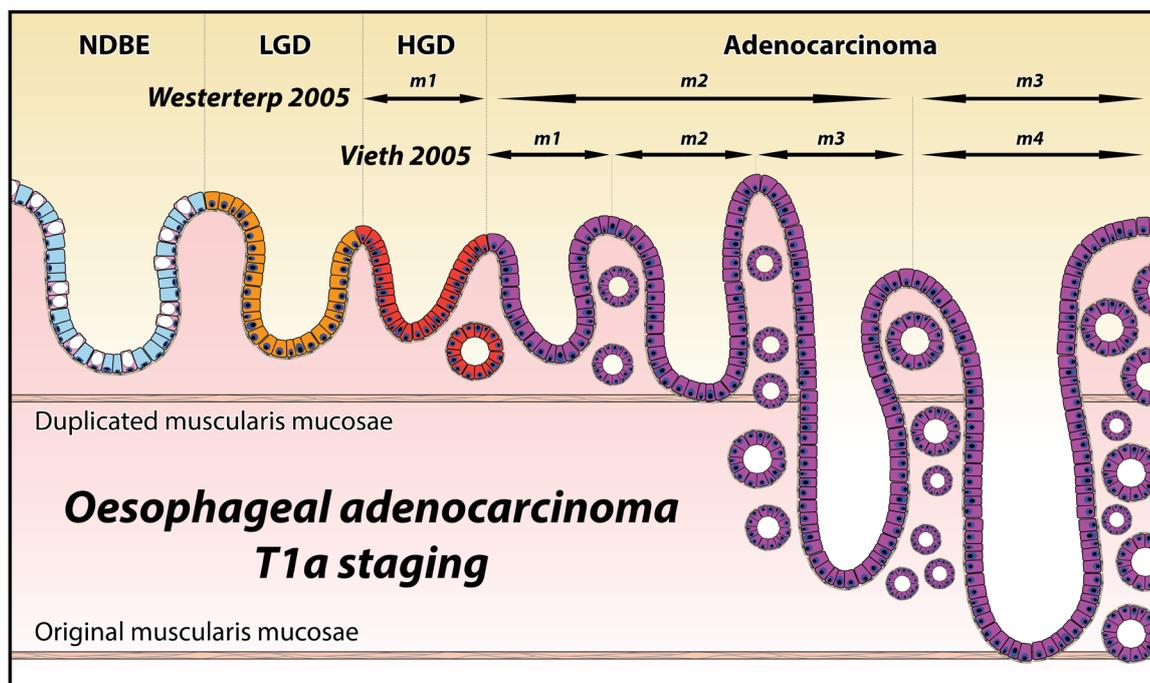

Figure 6: The two different systems of classification of the level of invasion of pT1a oesophageal adenocarcinoma). Reproduced with permission courtesy of Dr Marnix Jansen.

↑ Back

Note 14 – Lymphovascular invasion (Core)

Lymphovascular invasion is a known poor prognostic factor in oesophageal carcinomas and is designated a core element.^{20,32}

The value of subdividing lymphovascular invasion into large vessel (venous) and small vessels (lymphatic, capillary and venular) has not been investigated. However, recording of this type of data will be useful to aid further investigation. Identifying invasion into the extramural veins is also particularly important.

  **Back**

Note 15 – Perineural invasion (Non-core)

Perineural invasion is an uncommon finding in ER specimens and more studies are needed to validate its impact, therefore it is designated as a non-core element.

  **Back**

Note 16 – Margin status (Core)

Where there are multiple tumours, none of which involve a margin, the distance from the lesion nearest to the lateral/radial resection margin should be measured.

If the specimen is received piecemeal, the status of the margins may not be assessable. The lateral margins may not be assessable but the deep margin (which is more clinically relevant) can and should be assessed in piecemeal EMR.

Endoscopic mucosal resection (EMR) is done either 'en bloc' or piecemeal. Lateral margin assessment can only be done for en bloc resection specimen. If the EMR specimen is received piecemeal, the lateral margins may not be assessable but the deep margin (which is more important) can and should be assessed.

Endoscopic submucosal dissection (ESD) specimens allow better assessment of margins as they are likely to be done en bloc.

For multifocal tumours, the presence of a positive margin in any tumour should be indicated as 'positive', and the closest margin can be measured from any tumour in the specimen.

  **Back**

Note 17 – Coexistent pathology (Non-core)

Common coexisting pathologies other than Barrett oesophagus may include scar tissue, leiomyoma, squamous papilloma, etc.

  **Back**

Note 18 – Ancillary studies (Core and Non-core)

For oesophageal NECs, including MiNENs, the reporting of neuroendocrine marker expression and Ki-67 proliferation index are core elements. These elements are non-core for other types of oesophageal carcinomas.

Neuroendocrine neoplasms are classified into NETs, NECs and MiNENs. NETs are graded 1-3 using the mitotic count and Ki-67 proliferation index.²⁰ However, pure NETs are not considered within the scope of this dataset. Most NECs show marked cytological atypia, brisk mitotic activity, and are subclassified into small cell and large cell subtypes. NECs are considered high grade by definition.³³ MiNEN are usually composed of a poorly differentiated NEC component and an adenocarcinoma component. If MiNEN is suspected on morphology, immunohistochemistry is required to confirm neuroendocrine differentiation, usually applying synaptophysin and chromogranin A as a minimum.²⁰

p53 may be used to assess the presence of Barrett dysplasia in selected cases, though it is more useful in the endoscopic biopsy setting rather than for ER.

  [Back](#)

Note 19 – Pathological staging (Core)

Pathological staging according to the agreed criteria of the UICC¹² 9th edition and AJCC¹¹ 8th edition Cancer Staging Manuals is the most important factor to predict the survival of patients with oesophageal carcinomas. However, pathological staging is only applicable to specimens with sufficient tissue layers present.

For ER, usually T1 is used because of the absence of muscularis propria and adventitia.

It should be noted that although the pathological criteria T, N, M remain the same, the stage grouping is different from squamous cell carcinoma and adenocarcinoma.¹¹ The differentiation (grades) of the carcinomas is important criterion for the stage grouping for patients without receiving neoadjuvant therapy, before oesophagogastrectomy.¹¹

Reporting of pathological staging categories (pT, pN, pM) is based on the evidence available to the pathologist at the time of reporting. As indicated in the UICC¹² 9th edition and AJCC¹¹ 8th edition, the final stage grouping of a patient's tumour is based on a combination of pathological staging and other clinical and imaging information.

  [Back](#)

References

- 1 Merlin T, Weston A and Tooher R (2009). Extending an evidence hierarchy to include topics other than treatment: revising the Australian 'levels of evidence'. *BMC Med Res Methodol* 9:34.
- 2 International Collaboration on Cancer Reporting (2025). *Carcinoma of the Oesophagus Histopathology Reporting Guide, 3rd Edition*. Available from: <http://www.iccr-cancer.org/datasets/published-datasets/digestive-tract/carcinoma-of-the-oesophagus> (Accessed 11th December 2025).

- 3 Maes S, Haidry R and Bisschops R (2018). Can the depth of invasion of early esophageal cancer be predicted based on endoscopic evidence? *Minerva Chir* 73(4):385–393.
- 4 Zhang YM, Boerwinkel DF, Qin X, He S, Xue L, Weusten BL, Dawsey SM, Fleischer DE, Dou LZ, Liu Y, Lu N, Bergman JJ and Wang GQ (2016). A randomized trial comparing multiband mucosectomy and cap-assisted endoscopic resection for endoscopic piecemeal resection of early squamous neoplasia of the esophagus. *Endoscopy* 48(4):330–338.
- 5 Yamamoto H, Kawata H, Sunada K, Sasaki A, Nakazawa K, Miyata T, Sekine Y, Yano T, Satoh K, Ido K and Sugano K (2003). Successful en-bloc resection of large superficial tumors in the stomach and colon using sodium hyaluronate and small-caliber-tip transparent hood. *Endoscopy* 35(8):690–694.
- 6 Kim JS, Kim BW and Shin IS (2014). Efficacy and safety of endoscopic submucosal dissection for superficial squamous esophageal neoplasia: a meta-analysis. *Dig Dis Sci* 59(8):1862–1869.
- 7 Simic AP, Skrobic OM and Pesko PM (2019). A surgeon's role in the management of early esophageal, EGJ and gastric lesions. *Dig Dis* 37(5):355–363.
- 8 Participants in the Paris Workshop (2003). The Paris endoscopic classification of superficial neoplastic lesions: esophagus, stomach, and colon: November 30 to December 1, 2002. *Gastrointest Endosc* 58(6 Suppl):S3–43.
- 9 Inoue H, Kaga M, Ikeda H, Sato C, Sato H, Minami H, Santi EG, Hayee B and Eleftheriadis N (2015). Magnification endoscopy in esophageal squamous cell carcinoma: a review of the intrapapillary capillary loop classification. *Ann Gastroenterol* 28(1):41–48.
- 10 Sharma P, Shaheen NJ, Katzka D and Bergman J (2020). AGA clinical practice update on endoscopic treatment of Barrett's esophagus with dysplasia and/or early cancer: expert review. *Gastroenterology* 158(3):760–769.
- 11 Amin MB, Edge SB, Greene FL, Byrd DR, Brookland RK, Washington MK, Gershenwald JE, Compton CC, Hess KR, Sullivan DC, Jessup JM, Brierley JD, Gaspar LE, Schilsky RL, Balch CM, Winchester DP, Asare EA, Madera M, Gress DM and Meyer LR (eds) (2017). *AJCC Cancer Staging Manual, 8th Edition*, Springer, New York.
- 12 Brierley JD, MGiuliani M, O'Sullivan B, Rous B and Van Eycken E (eds) (2025). *Union for International Cancer Control. TNM Classification of Malignant Tumours, 9th Edition*, Wiley, USA.
- 13 Brierley JD, Asamura H, Van Eycken E and Rous B (eds) (2021). *Union for International Cancer Control. TNM Atlas, 7th Edition*, Wiley, USA.
- 14 College of American Pathologists (2021). *Protocol for the examination of specimens from patients with carcinoma of the esophagus*. Available from: https://documents.cap.org/protocols/Esophagus_4.2.0.0.REL_CAPCP.pdf (Accessed 4th November 2025).
- 15 Stein HJ, Feith M and Siewert JR (2000). Cancer of the esophagogastric junction. *Surg Oncol* 9(1):35–41.
- 16 Lam AK (2020). Application of pathological staging in esophageal squamous cell carcinoma. *Methods Mol Biol* 2129:19–31.

- 17 WHO Classification of Tumours Editorial Board (2019). *Digestive System Tumours. WHO Classification of Tumours, 5th Edition, Volume 1*. IARC Press, Lyon.
- 18 WHO Classification of Tumours Editorial Board (2024). *Digestive System Tumours, WHO Classification of Tumours, 5th Edition, Volume 1 - Corrigenda August 2024*. Available from: <https://publications.iarc.who.int/Book-And-Report-Series/Who-Classification-Of-Tumours/Digestive-System-Tumours-2019> (Accessed 11th October 2025).
- 19 Lam AK (2018). Application of pathological staging in esophageal adenocarcinoma. *Methods Mol Biol* 1756:93–103.
- 20 Odze RD, Lam AK, Ochiai A and Washington MK (2019). Tumours of the oesophagus. In: *Digestive System Tumours. WHO Classification of Tumours, 5th Edition.*, Lokuhetty D, White V, Watanabe R and Cree IA (eds), IARC Press, Lyon.
- 21 Fritz A, Percy C, Jack A, Shanmugaratnam K, Sobin L, Parkin DM and Whelan S (eds) (2020). *International Classification of Diseases for Oncology, Third Edition, Second Revision ICD-O-3.2*. Available from: http://www.iacr.com.fr/index.php?option=com_content&view=category&layout=blog&id=100&Itemid=577 (Accessed 17th November 2025).
- 22 Lam AK (2020). Updates on World Health Organization classification and staging of esophageal tumors: implications for future clinical practice. *Hum Pathol* 108:100–112.
- 23 Vieth M and Stolte M (2005). Pathology of early upper GI cancers. *Best Pract Res Clin Gastroenterol* 19(6):857–869.
- 24 Kaneshiro DK, Post JC, Rybicki L, Rice TW and Goldblum JR (2011). Clinical significance of the duplicated muscularis mucosae in Barrett esophagus-related superficial adenocarcinoma. *Am J Surg Pathol* 35(5):697–700.
- 25 Westerterp M, Koppert LB, Buskens CJ, Tilanus HW, ten Kate FJ, Bergman JJ, Siersema PD, van Dekken H and van Lanschot JJ (2005). Outcome of surgical treatment for early adenocarcinoma of the esophagus or gastro-esophageal junction. *Virchows Arch* 446(5):497–504.
- 26 Stolte M, Kirtil T, Oellig F, Vogel C, Mueller H, May A, Ell C and Wittenberg R (2010). The pattern of invasion of early carcinomas in Barrett's esophagus is dependent on the depth of infiltration. *Pathol Res Pract* 206(5):300–304.
- 27 Vieth M, Langner C, Neumann H and Takubo K (2012). Barrett's esophagus. Practical issues for daily routine diagnosis. *Pathol Res Pract* 208(5):261–268.
- 28 Manner H and Pech O (2015). Measurement of the tumor invasion depth into the submucosa in early adenocarcinoma of the esophagus (pT1b): Can microns be the new standard for the endoscopist? *United European Gastroenterol J* 3(6):501–504.
- 29 Yamashina T, Ishihara R, Nagai K, Matsuura N, Matsui F, Ito T, Fujii M, Yamamoto S, Hanaoka N, Takeuchi Y, Higashino K, Uedo N and Iishi H (2013). Long-term outcome and metastatic risk after endoscopic resection of superficial esophageal squamous cell carcinoma. *Am J Gastroenterol* 108(4):544–551.

- 30 Katada C, Muto M, Momma K, Arima M, Tajiri H, Kanamaru C, Ooyanagi H, Endo H, Michida T, Hasuike N, Oda I, Fujii T and Saito D (2007). Clinical outcome after endoscopic mucosal resection for esophageal squamous cell carcinoma invading the muscularis mucosae--a multicenter retrospective cohort study. *Endoscopy* 39(9):779–783.
- 31 Japan Esophageal Society (2017). Japanese Classification of Esophageal Cancer, 11th Edition: part I. *Esophagus* 14(1):1–36.
- 32 Lagarde SM, Phillips AW, Navidi M, Disep B, Immanuel A and Griffin SM (2015). The presence of lymphovascular and perineural infiltration after neoadjuvant therapy and oesophagectomy identifies patients at high risk for recurrence. *Br J Cancer* 113(10):1427–1433.
- 33 Milione M, Maisonneuve P, Spada F, Pellegrinelli A, Spaggiari P, Albarello L, Pisa E, Barberis M, Vanoli A, Buzzoni R, Pusceddu S, Concas L, Sessa F, Solcia E, Capella C, Fazio N and La Rosa S (2017). The clinicopathologic heterogeneity of grade 3 gastroenteropancreatic neuroendocrine neoplasms: morphological differentiation and proliferation identify different prognostic categories. *Neuroendocrinology* 104(1):85–93.