Neoplasia of the Testis - Orchidectomy Histopathology Reporting Guide

Family/Last name								
Given name(s)				Date	of birth	DI	D – MM ·	- YYYY
Patient identifiers			Date of req	uest		Acces	sion/Laborat	ory number
			DD - N	MM – YY	YY			
Elements in black te	ext are REQUIRED. El	ements in grey text	are RECOMME	NDED.				
CLINICAL INFORMAT	TION (Note 1) ry of testicular cancer	specify	🔾 Ca	nnot be asse	essed		select all that a	apply) (Note 5)
		,,		mensions (la	1	nour)]	
				mm	x	mm	x n	nm
			Di	mensions of	addition	al tumou	ir nodules	
Previous thera	apy, specify			mm	x	mm	x	mm
				mm	x	mm	x	mm
Other, <i>specify</i>				mm	x	mm	x	mm
OR	our markers within no um tumour markers (ere drawn			Invades hilar Invades sper Invades scro Other, <i>specif</i>	matic co tum			
Date		ug/L						
	IU/L D-H	cG IU/L	(Lis	IDENTIFIC <i>it overleaf or</i> <i>l origin of all</i>	separate	ely with	te 7) an indication	of the nature
OPERATIVE PROCED	URE (Note 3)			LOGICAL TU			ote 8) ation Classificati	ion of tumours
 Not specified Orchidectomy 	, partial		Pathology	y and genetics	of urinary	v system	and male genit	al organs (2016))
Right	◯ Left	Not specified			nour, sp	εσην της	e and percen	
Orchidectomy Right Other, <i>specify</i>	CLeft) Not specified					➡	%
•								%
TUMOUR FOCALITY (Note 4)						\Rightarrow	%
Cannot be ass	sessed						\Rightarrow	%
Unifocal Multifocal, <i>spe</i>	ecify number of tumo	ırs in specimen		Other, <i>specif</i> y	¥			

IC

CR

MICROSCOPIC EXTENT OF INVASION (Note 9)	Radical orchidectomy
Rete testis of stromal/interstitial type	Cannot be assessed
Not submitted	Spermatic cord margin involved
Not involved	Spermatic cord margin not involved
◯ Involved	☐ Other margin involved, <i>specify</i>
Epididymis	
Not submitted	
Not involved	COEXISTENT PATHOLOGY (Note 13)
Involved	○ None identified
Hilar fat	Hemosiderin-laden macrophages
Not submitted	Atrophy
Not involved	Other, <i>specify</i>
Involved	V
Tunica albuginea (white fibrous capsule around testicular	
parenchyma)	
0	
Not involved	ANCILLARY STUDIES (Note 14)
Involved	○ Not performed
Tunica vaginalic (either merothelial laver of the tunica	Performed, specify
Tunica vaginalis (either mesothelial layer of the tunica vaginalis)	
Not submitted	
 Not involved 	
Spermatic cord	RESPONSE TO NEOADJUVANT THERAPY (Note 15)
Not submitted	🔘 Response present
Not involved	Response absent
	O No prior treatment
Scrotal wall	Response cannot be assessed (explain reasons)
Not submitted	♥
Not involved	
LYMPHOVASCULAR INVASION (Note 10)	
Not identified Present	PATHOLOGIC STAGING (TNM 8th edition) ##^ (Note 16)
	m - multiple primary tumours
₩ Crocifu turno	🗌 r - recurrent
Specify type	y - post-therapy
	Primary tumour (pT)
INTRATUBULAR LESIONS (Note 11)	TX Primary tumour cannot be assessed
Germ cell neoplasia in situ	T0 No evidence of primary tumour
	Tis Germ cell neoplasia in situ
○ Not identified ○ Present	T1 Tumour limited to testis without lymphovascular
Other intratubular lesions	invasion
○ Not identified ○ Present	\bigcirc T1a* Tumour smaller than 3 cm in size
1	T1b* Tumour 3 cm or larger in size
Specify type	T2 Tumour limited to testis with lymphovascular
	invasion, or tumour invading hilar soft tissue or
	epididymis or penetrating visceral mesothelial layer covering the external surface of tunica albuginia with
	or without lymphovascular invasion
MARGIN STATUS (Note 12)	T3 Tumour invades spermatic cord with or without
Partial orchidectomy	lymphovascular invasion
Cannot be assessed	T4 Tumour invased scrotum with or without lymphovascular invasion
	* Subclassification of pT1 applies only to pure seminoma.
Not involved	## Used with the permission of the American College of Surgeons,
1	Chicago, Illinois. The original source for this information is the
Distance of tumour from	AJCC Cancer Staging Manual, Eighth Edition (2016) published by Springer Science+Business Media.
closest margin mm	 Please note that implementation of AJCC TNM 8th edition has
-	been deferred until January 2018 in some jurisdictions. UICC 7th edition or AJCC 7th edition may be useful in the interim.
	, a callon of foce for callon may be useful in the interint.

Scope

The dataset has been developed for the reporting of both partial and radical orchidectomy specimens from patients with neoplasia of the testis. The protocol applies to all germ cell and sex cord-stromal tumours of the testis. Paratesticular malignancies are excluded. This dataset does not include information on the excision of residual masses after chemotherapy. A separate dataset is available for the reporting of retroperitoneal lymphadenectomy specimens. For bilateral tumours, complete a separate dataset for each.

Note 1 - Clinical information (Recommended)

Reason/Evidentiary Support

This is a recommended rather than a required item as it is the responsibility of the clinician requesting the pathological examination of a specimen to provide information that will have an impact on the diagnostic process or affect its interpretation. The use of a standard pathology requisition/request form including a checklist of important clinical information is strongly encouraged to help ensure that relevant clinical data is provided by the clinicians with the specimen.

Relevant past medical history and known risk factors associated with testicular tumours should be provided, including ethnicity, cryptorchidism (and location of testis; intrascrotal, inguinal, intraabdominal), history of orchidopexy, prior testicular germ cell tumour, family history of testicular tumours and clinical syndromes associated with testicular tumours.

Any recent history of injury or torsion or of previous chemotherapy may cause extensive or complete tumour necrosis which will affect the morphology of the remaining viable tumour.

1 Back

Note 2 - Serum tumour markers (Recommended)

Reason/Evidentiary Support

The serum tumour markers, alpha-fetoprotein (AFP), beta subunit of human chorionic gonadotropin (b-hCG), and lactate dehydrogenase (LDH), play an essential role in the management of men with testicular tumours and have been included in the staging system for testicular tumours as an "S" stage.¹ The "S" stage is usually based on the **post**-orchidectomy serum tumour marker values, which reflect the degree of marker production by the patient's metastatic disease and correlate best with prognosis. In advanced disease, the marker levels closest to the start of chemotherapy should be used to determine the final "S" stage and may significantly differ (higher or lower) than pre-orchidectomy markers. In select cases of advanced disease when orchidectomy is deferred until after chemotherapy, the markers used for staging are not obtained post-orchidectomy. It is important to recognize the half-life of b-hCG (1–3 days) and AFP (5–7 days) when assigning the "S"

stage to a patient with declining markers post-orchidectomy. Patients with AFP or b-hCG that decline at or more rapidly than the expected half-life following orchidectomy and have no evidence of metastatic disease on imaging should be followed until marker normalization or rise in order to differentiate between Stage IA/B and Stage IS disease. The latter implies metastatic disease is present even when not apparent on imaging.

Since the tumour markers obtained prior to orchidectomy are typically what is available to the pathologist, in most cases, the pathologist is not able to assign the "S" stage and notation of "SX" should be used, similar to when nodal and metastasis stages cannot be assigned. Nevertheless, the pre-orchidectomy marker levels are important and should be provided to the pathologist whenever possible. The occurrence of elevated serum levels of AFP or b-hCG may indicate the need for additional sections of certain specimens if the initial findings do not account for such elevations. For each marker, notation of the level and date it was drawn or the lack of availability should be noted in the pathology report. In addition, for LDH, the upper limit of normal for the assay should be provided when available. Ideally serum makers would be a 'required' data item, however there is often difficulty with obtaining these at the time of reporting. There are also occasional testes removed for trauma which have incidental germ cell tumours.

Group	Т	Ν	Μ	S
Stage 0	pTis	N0	M0	S0
Stage I	pT1-4	N0	MO	SX
Stage IA	pT1	N0	M0	S0
Stage IB	pT2	N0	M0	S0
	pT3	N0	M0	S0
	pT4	N0	M0	S0
Stage IS	Any pT/TX	N0	M0	S1-3
Stage II	Any pT/TX	N1,N2,N3	M0	SX
Stage IIA	Any pT/TX	N1	M0	S0
	Any pT/TX	N1	M0	S1
Stage IIB	Any pT/TX	N2	M0	S0
	Any pT/TX	N2	M0	S1
Stage IIC	Any pT/TX	N3	MO	S0
-	Any pT/TX	N3	M0	S1
Stage III	Any pT/TX	Any N	M1	SX
Stage IIIA	Any pT/TX	Any N	M1a	S0
	Any pT/TX	Any N	M1a	S1
Stage IIIB	Any pT/TX	N1,N2,N3	MO	S2
	Any pT/TX	Any N	M1a	S2
Stage IIIC	Any pT/TX	N1,N2,N3	M0	S3
	Any pT/TX	Any N	M1a	S3
	Any pT/TX	Any N	M1b	Any S

Anatomic Stage/Prognostic Groups

Prognostic Factors

Serum Tumour Markers (S)

SX	Serum marker studies not available or performed				
S0	Serum marker	Serum marker study levels within normal limits			
	<u>LDH</u>	<u>hCG (mIU/mL)</u>	<u>AFP (ng/mL)</u>		
S1	<1.5 x #N and	<5,000 and	<1,000		
S2	1.5-10 x #N or	5,000-50,000 or	1,000-10,000		
S3	>10 x #N or	>50,000 or	>10,000		

N indicates the upper limit of normal for the LDH assay.

The Serum Tumour Markers (S) category comprises the following:

- AFP half-life 5 to 7 days
- hCG half-life 1 to 3 days
- LDH.

1 Back

Note 3 - Operative procedure (Required)

Reason/Evidentiary Support

Whether the surgical procedure is a radical or partial orchidectomy must be stated, as this will influence the assessment of surgical margins. For bilateral tumours, complete a separate dataset for each testis.

1 Back

Note 4 - Tumour focality (Required)

Reason/Evidentiary Support

There is no specific paper dealing with multifocality in germ cell tumours, however many show multifocal tumours which may coalesce together to form a complex multifocal nodule. The noting of multifocality is important, as the separate nodules may contain different tumour elements which may affect prognosis.² Secondly, the determination of maximum tumour diameter depends on whether the tumours are multifocal or unifocal. Rare testicular tumours may be associated with multifocality and suggest a variety of syndromes.³

1 Back

Note 5 - Maximum tumour dimension (largest tumour) (Required)

Reason/Evidentiary Support

It has been shown in a number of studies that the maximum tumour dimension has prognostic significance, especially in seminomas.⁴ In a pooled analysis of data from four large cohort studies (638 patients) of patients with stage I seminoma, size (tumour size> 4 cm) was independently predictive of recurrence at five years on multivariate analysis. If the tumour was >4 cm, there was a two-fold increased risk of recurrence. In another study on multivariable analysis, tumour size above median (cut-point of 3 cm) was a predictor for relapse, HR 1.87 (95% Confidence Interval (CI) 1.15–3.06)).⁵ The 3-year relapse risk based on the primary tumour size alone increased from 9% for a 1 cm primary tumour to 26% for an 8 cm tumour.⁵ This is supported by other studies, especially for seminoma.⁶

The evidence for the importance of size in non-seminomatous germ cell tumours is less well established, as other factors (vascular invasion) are more important. However, as it is often not apparent whether the tumour is a seminoma or non-seminoma on macroscopy, size measurement is required. We suggest that when there is multifocality, the longest diameter of the largest focus be recorded and that the maximum diameter of the additional nodules also be recorded. Where the nodules coalesce, this may be difficult to calculate. Evidence for the relevance of this is disputed but we suggest that tumours should be counted as separate if there is intervening parenchyma.

1 Back

Note 6 - Macroscopic extent of invasion (Required)

Reason/Evidentiary Support

The macroscopic extent of the disease may be difficult to discern even on close inspection of the testis and hilar structures. The vast majority of radical orchidectomies will not include the scrotum unless the surgeon finds evidence of invasion at surgery. The testis parenchyma is bound by the tunica albuginea except in the region where the rete testis connects with the epididymis and vas deferens. Adjacent to the hilum in this area is a small amount of hilar fat. The tunica albuginea is bound by a double layer of mesothelium, termed the tunica vaginalis (Figure 1). Involvement of the hilar soft tissue epididymis or tunica vaginalis may be challenging to detect. Also diffusely infiltrative tumours such as intertubular seminoma which infiltrate between the tubules may not be easy to detect, meaning that the size of the tumour may in fact be larger than that suspected macroscopically. Therefore all suspected areas of invasion seen macroscopically should be conformed microscopically by appropriate sampling for confirmation (see below).

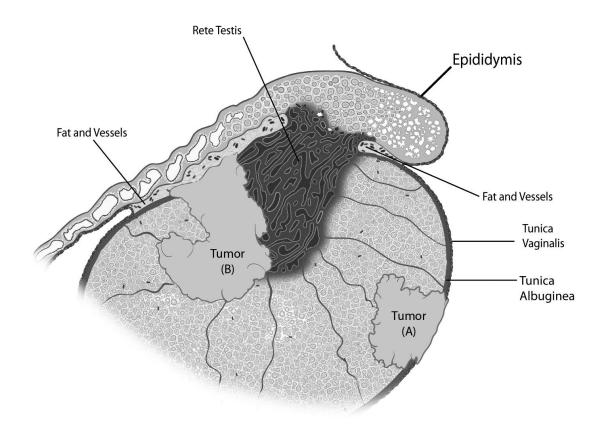

Figure 1. Diagrammatic representation of a tumor (Tumor A) invading the tunica vaginalis, perforating through the mesothelium, and another tumor (Tumor B) partly involving the rete testis and invading the hilar soft tissue. Figure courtesy of Satish K. Tickoo. MD. Source: College of American Pathologists (CAP) *Protocol for the examination of specimens from patients with malignant germ cell and sex cord-stromal tumors of the testis (October 2013).*

1 Back

Note 7 - Block identification key (Recommended)

Reason/Evidentiary Support

The origin/designation of all tissue blocks should be recorded and it is preferable to document this information in the final pathology report. This is particularly important should the need for internal or external review arise. The reviewer needs to be clear about the origin of each block in order to provide an informed specialist opinion. If this information is not included in the final pathology report, it should be available on the laboratory computer system and relayed to the reviewing pathologist. Recording the origin/designation of tissue blocks also facilitates retrieval of blocks, for example for further immunohistochemical or molecular analysis, research studies or clinical trials.

Tumour sampling should be generous to ensure documentation of all tumour types present. Germ cell tumours should, as a minimum be sampled at 1 block per cm of tumour. However while this may be adequate for a non seminomatous germ cell tumour, to represent different elements, it has been

recommended that seminomas are more generously sampled than this, as small foci of non seminoma will change patient management; if the tumour is small (less than 2 cm) it can be completely sampled.⁷ Pure seminomas should be sampled especially thoroughly to exclude small areas on non- seminomatous germ cell tumour. It is important that blocks include the adjacent testicular parenchyma to allow for the assessment of lymphovascular invasion (LVI) and germ cell neoplasia in situ (GCNIS).

Different areas of the tumour must be sampled, particularly including haemorrhagic and necrotic areas and solid/fleshy areas. All of the haemorrhagic tumour must be blocked, as choriocarcinoma is often haemorrhagic with little residual viable tumour.

Sections of tumour should include at least one section showing the relation of the tumour to the testicular hilum. If the tumour is well away from the hilum, there should be a separate section of the hilum clearly showing this region is free of tumour.

Sections of tumour should include the adjacent tunica albuginea and vaginalis and adjacent testicular parenchyma. Sections of uninvolved testicular parenchyma should be included. A block from the cord resection margin should be taken. This block should be taken prior to incision of the tumour to avoid contamination.⁸

Orchidectomy specimens for clinically localised disease

Blocks are selected to represent:

- the cord resection margin and base of cord (further cord blocks depending on macroscopy)
- the relationship of the tumour(s) to the rete testis, epididymis and cord
- the minimum distance of the tumour to the nearest inked resection margin for partial orchidectomies
- all areas of the tumour(s) with different macroscopic appearances (solid, cystic, pale or haemorrhagic)
- adjacent testis including the tunica albuginea (and vaginalis), a common site for vascular invasion
- uninvolved testis.

It is recommended that a record is kept of a good representative paraffin block of tumour and whether frozen tissue has been stored.



Note 8 - Histological tumour type (Required)

Reason/Evidentiary Support

The classification of testicular tumours is taken from the World Health Organisation (WHO) 2016 classification.⁹

WHO classification of tumours of the testis and paratesticular tissue^{a9}

Descriptor	ICD-O
	codes
Germ cell tumours derived from germ cell neoplasia in situ (GCNIS)	
Non-invasive germ cell neoplasia	
Germ cell neoplasia in situ	9064/2
Specific forms of intratubular germ cell neoplasia	
Tumours of one histological type (pure tumours)	
Seminoma	9061/3
Seminoma with syncytiotrophoblast cells	
Non-seminomatous germ cell tumours	
Embryonal carcinoma	9070/3
Yolk sac tumour, postpubertal-type	9071/3
Trophoblastic tumours	
Choriocarcinoma	9100/3
Non-choriocarcinomatous trophoblastic tumours	
Placental site trophoblastic tumour	9104/3
Epithelioid trophoblastic tumour	9105/3
Cystic trophoblastic tumour	
Teratoma, postpubertal-type	9080/3
Teratoma with somatic-type malignancies	9084/3
Non-seminomatous germ cell tumours of more than one histological type	
Mixed germ cell tumours	9085/3
Germ cell tumours of unknown type	
Regressed germ cell tumours	9080/1
Germ cell tumours unrelated to germ cell neoplasia in situ	
Spermatocytic tumour	9063/3
Teratoma, prepubertal type	9084/0
Dermoid cyst	
Epidermoid cyst	
Well-differentiated neuroendocrine tumour (monodermal teratoma)	8240/3
Mixed teratoma and yolk sac tumour, prepubertal-type	9085/3
Yolk sac tumour, prepubertal-type	9071/3
Sex cord-stromal tumours	
Pure tumours	
Leydig cell tumour	8650/1
Malignant Leydig cell tumour	8650/3
Sertoli cell tumour	8640/1
Malignant Sertoli cell tumour	8640/3

Descriptor	ICD-O
	codes
Large cell calcifying Sertoli cell tumour	8642/1
Intratubular large cell hyalinizing Sertoli cell tumour	8643/1
Granulosa cell tumour	
Adult granulosa cell tumour	8620/1
Juvenile granulosa cell tumour	8622/0
Tumours in the fibroma-thecoma group	8600/0
Mixed and unclassified sex cord-stromal tumours	
Mixed sex cord-stromal tumour	8592/1
Unclassified sex cord-stromal tumour	8591/1
Tumour containing both germ cell and sex cord-stromal elements	
Gonadoblastoma	9073/1

a The morphology codes are from the International Classification of Diseases for Oncology (ICD-O). Behaviour is coded /0 for benign tumours; /1 for unspecified, borderline, or uncertain behaviour; /2 for carcinoma in situ and grade III intraepithelial neoplasia; and /3 for malignant tumours.

© WHO/International Agency for Research on Cancer (IARC). Reproduced with permission

Percentage of different tumour components in mixed germ cell tumours

The percentage of the different tumour elements has been shown to be predictive of the relapse risk in non-seminomatous germ cell tumours (NSGCT), especially the percentage of embryonal carcinoma. As well as the percentage of embryonal carcinoma as a core data item, the approximate percentages of other tumour elements should also be given. The presence of LVI, embryonal carcinoma and yolk sac tumour were risk factors for relapse in a study of 132 patients.¹⁰ A second study showed that 25/85 men who had predominantly embryonal carcinoma histology relapsed.¹¹ Of 93 men with stage I NSGCTs who were placed in a surveillance study following orchidectomy, 81 men had predominantly embryonal carcinoma component in their primary tumour and a third of these developed metastases, whereas none of the men lacking an embryonal carcinoma component developed metastases (p=0.05).¹² An older surveillance study in 373 men with stage I NSGCT suggested that 'undifferentiated cells' and the absence of yolk sac elements in the primary tumour were able to identify men with a high risk of relapse.¹³

Giving 'exact' percentages in a mixed non-seminomatous germ cell tumour may be challenging, as some elements may be extremely small, and it may occasionally be difficult to distinguish closely intermingled elements (such as yolk sac tumour and embryonal carcinoma). We suggest that only basic 'eyeball' style quantitation is required. For example, the difference between 10% embryonal carcinoma and 90% embryonal carcinoma may be important in determining the need to adjuvant therapy. However a difference of 5 or 10% is likely insignificant. For NSGCTs which are of pure type, then the percentage of the pure type should be listed as 100%.

Mention of areas of scarring is helpful, particularly in pure seminoma or teratoma cases as they may indicate areas of regression, which might have represented other tumour types. These findings can explain the occasional discordance between the orchidectomy tumour type and that seen in metastatic deposits.

1 Back

Note 9 - Microscopic extent of invasion (Required and Recommended)

Reason/Evidentiary Support

<u>Rete testis</u>

Rete testis invasion is the direct invasion of tumour into the stroma of the rete testis and does not include pagetoid spread of GCNIS into the tubules of the rete.⁴ In the pooled cohort surveillance study of pure seminomas, rete testis invasion was independently predictive of recurrence at five years on multivariate analysis, conferring an increased risk of recurrence by a factor of 1.7 (95% CI 1.1–2.6).⁴ Other studies of pure seminoma show differing results. Two cohort analyses of 425 and 744 patients respectively confirmed this.^{6,14} However, two other studies of 685 patients⁵ and 1954 patients¹⁵ showed that rete testis invasion was not a significant predictor for relapse when compared with tumour size.

For NSGCTs, there is less evidence that rete testis invasion is an important prognostic factor,¹⁶ probably because other factors such as the percentage of embryonal carcinoma and vascular invasion are more important.

Rete testis invasion and tumour size are also interdependent. It should be noted that most of the studies listed above did not include formal prospective pathological review and were a retrospective assessment of pathological reports by clinicians. Data on rete testis involvement was missing in many cases, and there is doubt in some studies whether pagetoid invasion of the rete was assessed. A survey of recent practice in Europe showed many pathologists did not distinguish between pagetoid and interstitial invasion of the rete.¹⁷ Rete testis and tumour size were not part of the TNM 7th edition^{1,18} however tumour size using a cut off of 3 cm has now been incorporated into the American Joint Committee on Cancer (AJCC) 8th edition¹⁹ for pure seminomas only, separating the pT1 stage into pT1a and pT1b. Both rete testis invasion and size are used by many clinicians to determine adjuvant chemotherapy and are part of existing European clinical guidelines.^{20,21}

Hilar soft tissue invasion

Invasion of the hilar soft tissues is a common mode of extratesticular spread.²² One study has shown that it predicts high stage at presentation,¹⁶ but there has been previously no consensus on the correct way to stage hilar soft tissue invasion¹⁷ Following a consultation conference by the International Society of Urological Pathologists (ISUP)²³ and adoption by the AJCC 8th edition¹⁹ it has been decided to stage soft tissue invasion as pT2. Soft tissue invasion has been defined as 'invasion of the adipose tissue and soft fibrous connective tissue present...beyond the boundaries of the rete testis.¹⁹

Epididymal invasion

There is no evidence on the prognostic significance of epididymal invasion. Although in previous editions of AJCC¹⁸ and Union for International Cancer Control (UICC)¹ manuals (7th editions) it has been designated as pT1, the evidence and consensus for pT2 staging of soft tissue has necessitated a

redesignation of epididymal invasion as pT2 in the AJCC 8th edition¹⁹ as it is normally secondary to this.

Direct invasion of the cord

This is regarded as a core data item as it is required for TNM staging but evidence on its prognostic significance in seminoma is lacking. In a large cohort study of stage I seminoma, spermatic cord invasion was not found to be independently prognostic for recurrence.¹⁴ In contrast, it was identified as an adverse prognostic factor in another study.²⁴ In a review of 326 testicular germ cell tumours, of which 79 had tumour in the spermatic cord, most cases (72%) were thought to be due to contamination compared to 19% cases of true involvement and with 8.9% showing both contamination and true involvement.⁸ Spermatic cord contamination was most frequently seen with seminomas. To differentiate cord invasion from hilar soft tissue invasion, it has been defined as 'tumour extending beyond the angle between the epididymis and spermatic cord proper or tumour surrounding the vas deferens'.¹⁹

1 Back

Note 10 - Lymphovascular invasion (Required and Recommended)

Reason/Evidentiary Support

In several studies, the presence of vascular space has been correlated with a significantly elevated risk for distant metastasis, particularly in NSGCTS. Some clinicians manage the patients with clinical stage I disease that lack evidence of lymphatic or vascular invasion in their orchidectomy specimens by surveillance.

Most of the previous studies on LVI appear not to use immunochemistry routinely in its diagnosis. Although one recent paper suggests that the routine use of immunochemistry to identify LVI may be helpful, further studies are needed and at present we recommend that diagnosis should be made on H&E backed up by immunochemistry for lymphovascular vessels in challenging cases.²⁵

We recommend that vascular invasion be called either present or 'not identified' as equivocation in the report is unhelpful to the clinician. We advise restricting the definition of vascular invasion so that those cases which are equivocal are assigned as 'not identified'. Vascular invasion is much more likely to be seen at the periphery of the tumour than within the centre of solid tumour masses. It is often seen in fibrous bands surrounding or intersecting the main tumour mass, as well as in the region of rete testis. LVI may be seen in the tunica albuginea, spermatic cord vessels or the parenchyma of the testis. All warrant a stage of pT2.

In seminoma, although vascular invasion is a statistically significant factor for predicting for relapse in occasional small historical cohort studies,²⁶ it has not proved independently statistically significant in stage I seminoma in large cohort pooled studies;^{4,14} however, it was found significant in a recent cohort of 1954 patients.¹⁵ This may be secondary to the frequent presence of tumour smearing artefact in seminoma, making identification of genuine LVI challenging.

For NSGCTs, LVI has been shown in multiple studies to be a powerful predictor of metastatic disease and recurrence.^{10,12,27-32}

If LVI is present in a mixed or combined germ cell tumour, it is good practice to state which subtype of tumour is showing the LVI as this may alter clinical management if it was an embryonal carcinoma component showing LVI versus classical seminoma. Indicating that a case is 'uncertain' for vascular invasion is unhelpful for the treatment of patients with germ cell tumours.

1 Back

Note 11 - Intratubular lesions (Required and Recommended)

Reason/Evidentiary Support

The term germ cell neoplasia in situ (GCNIS) has replaced the previous terms, carcinoma in situ (CIS), intratubular germ cell neoplasia, unclassified (IGCNU) and testicular intraepithelial neoplasia (TIN). None of the previous terms was entirely correct and led to much confusion in the literature. GCNIS is not a 'carcinoma' nor is it 'intra-epithelial', and the term IGCNU, was confusing due to the use of the term 'unclassified' which many replaced by 'undifferentiated'.

In fact, the true in situ area for the development of germ cell tumours is in a specific intratubular location, the 'spermatogonial niche' between the basement membrane and the tight junctions between adjacent Sertoli cells.

GCNIS is the precursor lesion for the most common variants of invasive germ cell tumours. Although not a prognostic factor, it should be a core item, as its absence may raise the suspicion of a non-GCNIS associated tumour, which have differing prognosis and treatments, as well as the possibility that the tumour is a non-germ cell tumour mimic of a germ cell tumour (notably some Sertoli cell tumours).

'Pagetoid' invasion of the rete testis occurs when GCNIS-like cells infiltrate the epithelial cells of the rete but do not invade the rete stroma. The significance of pagetoid type rete invasion is unknown but is generally accepted that these represent infiltration of GCNIS rather than invasive seminoma.

1 Back

Note 12 - Margin status (Required)

Reason/Evidentiary Support

Whether the surgical procedure is a radical or partial orchidectomy must be stated, as this will influence the assessment of surgical margins. Specifically, in the case of partial orchidectomy specimens, it is important that the intratesticular surgical margin is carefully evaluated to ensure that no residual tumour is present in the remaining testis.

For radical orchidectomies there is little evidence that surgical margin status has been studied as an independent prognostic factor separately from stage and other known indicators. The only true surgical margin is the spermatic cord margin in a usual radical orchidectomy and involvement with stromal invasion is rare. Very rarely in a widely invasive tumour, scrotal skin may be included. This should be easily apparent in such cases, and it would be appropriate to state whether the scrotal skin margin was invaded by tumour.

Occasionally the spermatic cord margin may include vessels showing vascular invasion by tumour. This is vascular invasion, and does not represent a positive margin.

1 Back

Note 13 - Coexistent pathology (Recommended)

Reason/Evidentiary Support

'Burnt out' germ cell tumours may present as scarring, with the presence of hemosiderin-laden macrophages, and intratubular calcification, with surrounding GCNIS and must be carefully evaluated. Signs of testicular dysgenesis, androgen insensitivity, Klinefelter's syndrome or other intersex conditions may be identified or suggested by close examination of the testicular parenchyma. These might include residual gonadoblastoma or ovarian type tissue for intersex conditions. Leydig cell hyperplasia which may be correlated with b-hCG elevation and testicular atrophy may also be seen in dysgenetic gonads (e.g. dysgenesis or androgen-insensitivity syndrome).^{33,34}

It may be helpful to give the status of the surrounding parenchyma to the tumour: especially the amount of spermatogenesis present and degree of atrophy. The status of the parenchyma is of great importance in some types of testicular neoplasm (prepubertal type teratoma in particular) and also may indicate the functioning status of the contralateral testis.

1 Back

Note 14 - Ancillary findings (Recommended)

Reason/Evidentiary Support

Most testicular tumours can be identified on histological examination, though some difficulties may be encountered in differentiating between some types. Immunohistochemistry may be extremely helpful in distinguishing between tumour types and may be helpful in some cases.³⁵

Isochromosome i(12p) FISH testing which, although not entirely specific, may be a useful additional test in confirming a tumour as a germ cell tumour related to GCNIS as opposed to a type unrelated to GCNIS such as prepubertal type teratomas and prepubertal type yolk sac tumours.³⁶

1 Back

Note 15 - Response to neoadjuvant therapy (Recommended)

Reason/Evidentiary Support

Occasionally patients with advanced disease and raised tumour markers are treated with chemotherapy prior to orchidectomy. When the orchidectomy is performed it may show evidence of residual disease. The prefix y is used when staging cases after treatment.

1 Back

Note 16 - Pathologic staging (Required)

Reason/Evidentiary Support

This dataset includes the AJCC TNM 8th edition definitions.¹⁹ The implementation of AJCC TNM 8th edition has been deferred until January 2018 in some jurisdictions. AJCC 7th edition¹⁸ or UICC 7th edition¹ may be useful in the interim. If TNM 7th edition is used the following points should be noted:

- Epididymal invasion is staged as T2 by AJCC 8th edition and T1 by UICC and AJCC 7th editions.
- Soft tissue invasion is staged as T2 by AJCC 8th edition and T3 by UICC and AJCC 7th editions.
- Pure seminomas may be substaged as pT1a if less than 3 cm and pT1b if more than 3 cm by AJCC 8th edition whereas there is no division in UICC and AJCC 7th editions.

The classification applies only to germ cell tumours of the testis. Although pathologists may not be aware of specific levels to allow stage grouping, the details are provided here for information. Primary testicular germ cell tumours are occasionally removed after therapy, especially when patients present with widespread metastases. In these cases, we suggest filling out both the Orchidectomy datasheet, adding y as a prefix to the TNM classification and adding in an open comment section, the percentage of necrosis seen. The extent of primary tumour is usually classified after radical orchidectomy, and, for this reason a *pathologic* stage is assigned.

Note: Except for pTis and pT4, extent of primary tumour is classified by radical orchidectomy. TX may be used for other categories in the absence of radical orchidectomy. The prefix y is used for post-chemotherapy orchidectomy specimens.

1 Back

References

- 1 International Union against Cancer (UICC) (2009). *TNM Classification of Malignant Tumours* (*7th edition*). Sobin L, Gospodarowicz M and Wittekind C (eds).Wiley-Blackwell, Chichester, UK and Hoboken, New Jersey..
- 2 Ulbright TM (2004). *Testicular and paratesticular tumors*. Sternberg's Diagnostic Surgical Pathology. SE M. Lippincott Williams & Wilkins, Philadelphia, PA.
- 3 Kratzer SS, Ulbright TM, Talerman A, Srigley JR, Roth LM, Wahle GR, Moussa M, Stephens JK, Millos A and Young RH (1997). Large cell calcifying Sertoli cell tumor of the testis: contrasting features of six malignant and six benign tumors and a review of the literature. *Am J Surg Pathol* 21(11):1271-1280.
- 4 Warde P, Specht L, Horwich A, Oliver T, Panzarella T, Gospodarowicz M and von der Maase H (2002). Prognostic factors for relapse in stage I seminoma managed by surveillance: a pooled analysis. *J Clin Oncol* 20(22):4448-4452.
- 5 Chung P, Daugaard G, Tyldesley S, Atenafu EG, Panzarella T, Kollmannsberger C and Warde P (2015). Evaluation of a prognostic model for risk of relapse in stage I seminoma surveillance. *Cancer Med* 4(1):155-160.
- Aparicio J, Maroto P, Garcia del Muro X, Sanchez-Munoz A, Guma J, Margeli M, Saenz A, Sagastibelza N, Castellano D, Arranz JA, Hervas D, Bastus R, Fernandez-Aramburo A, Sastre J, Terrasa J, Lopez-Brea M, Dorca J, Almenar D, Carles J, Hernandez A and Germa JR (2014).
 Prognostic factors for relapse in stage I seminoma: a new nomogram derived from three consecutive, risk-adapted studies from the Spanish Germ Cell Cancer Group (SGCCG). Ann Oncol 25(11):2173-2178.
- RCPath (Royal College of Pathologists) (2014). Dataset for the histological reporting of testicular neoplasms. Available from: https://www.rcpath.org/resourceLibrary/dataset-for-the-histological-reporting-of-testicular-neoplasms.html (Accessed 1st March 2017).

- 8 Nazeer T, Ro JY, Kee KH and Ayala AG (1996). Spermatic cord contamination in testicular cancer. *Mod Pathol* 9(7):762-766.
- 9 World Health Organization (2016). *World Health Organization (WHO) Classification of tumours. Pathology and genetics of the urinary system and male genital organs*. Moch H, Humphrey PA, Reuter VE, Ulbright TM. IARC Press, Lyon, France.
- 10 Atsu N, Eskicorapci S, Uner A, Ekici S, Gungen Y, Erkan I, Uygur MC and Ozen H (2003). A novel surveillance protocol for stage I nonseminomatous germ cell testicular tumours. *BJU Int* 92(1):32-35.
- 11 Nicolai N and Pizzocaro G (1995). A surveillance study of clinical stage I nonseminomatous germ cell tumors of the testis: 10-year followup. *J Urol* 154(3):1045-1049.
- 12 Dunphy CH, Ayala AG, Swanson DA, Ro JY and Logothetis C (1988). Clinical stage I nonseminomatous and mixed germ cell tumors of the testis. A clinicopathologic study of 93 patients on a surveillance protocol after orchiectomy alone. *Cancer* 62(6):1202-1206.
- Read G, Stenning SP, Cullen MH, Parkinson MC, Horwich A, Kaye SB and Cook PA (1992).
 Medical Research Council prospective study of surveillance for stage I testicular teratoma.
 Medical Research Council Testicular Tumors Working Party. J Clin Oncol 10(11):1762-1768.
- 14 Kamba T, Kamoto T, Okubo K, Teramukai S, Kakehi Y, Matsuda T and Ogawa O (2010). Outcome of different post-orchiectomy management for stage I seminoma: Japanese multiinstitutional study including 425 patients. *Int J Urol* 17(12):980-987.
- 15 Mortensen MS, Lauritsen J, Gundgaard MG, Agerbaek M, Holm NV, Christensen IJ, von der Maase H and Daugaard G (2014). A nationwide cohort study of stage I seminoma patients followed on a surveillance program. *Eur Urol* 66(6):1172-1178.
- 16 Yilmaz A, Cheng T, Zhang J and Trpkov K (2013). Testicular hilum and vascular invasion predict advanced clinical stage in nonseminomatous germ cell tumors. *Mod Pathol* 26(4):579-586.
- 17 Berney DM, Algaba F, Amin M, Delahunt B, Comperat E, Epstein JI, Humphrey P, Idrees M, Lopez-Beltran A, Magi-Galluzzi C, Mikuz G, Montironi R, Oliva E, Srigley J, Reuter VE, Trpkov K, Ulbright TM, Varma M, Verrill C, Young RH, Zhou M and Egevad L (2015). Handling and reporting of orchidectomy specimens with testicular cancer: areas of consensus and variation among 25 experts and 225 European pathologists. *Histopathology* 67(3):313-324.
- 18 Edge SE, Byrd DR, Compton CC, Fritz AG, Greene FL and Trotti A (eds) (2010). *AJCC Cancer* Staging Manual 7th ed., New York, NY.: Springer.

- 19 Amin M.B., Edge, S., Greene, F.L., Byrd, D.R., Brookland, R.K., Washington, M.K., Gershenwald, J.E., Compton, C.C., Hess, K.R., Sullivan, D.C., Jessup, J.M., Brierley, J.D., Gaspar, L.E., Schilsky, R.L., Balch, C.M., Winchester, D.P., Asare, E.A., Madera, M., Gress, D.M., Meyer, L.R. (Eds.) (2017). *AJCC Cancer Staging Manual 8th ed.* Springer, New York.
- 20 Schmoll HJ, Jordan K, Huddart R, Pes MP, Horwich A, Fizazi K and Kataja V (2010). Testicular non-seminoma: ESMO Clinical Practice Guidelines for diagnosis, treatment and follow-up. *Ann Oncol* 21 Suppl 5:v147-154.
- 21 Krege S, Beyer J, Souchon R, Albers P, Albrecht W, Algaba F, Bamberg M, Bodrogi I, Bokemeyer C, Cavallin-Stahl E, Classen J, Clemm C, Cohn-Cedermark G, Culine S, Daugaard G, De Mulder PH, De Santis M, de Wit M, de Wit R, Derigs HG, Dieckmann KP, Dieing A, Droz JP, Fenner M, Fizazi K, Flechon A, Fossa SD, del Muro XG, Gauler T, Geczi L, Gerl A, Germa-Lluch JR, Gillessen S, Hartmann JT, Hartmann M, Heidenreich A, Hoeltl W, Horwich A, Huddart R, Jewett M, Joffe J, Jones WG, Kisbenedek L, Klepp O, Kliesch S, Koehrmann KU, Kollmannsberger C, Kuczyk M, Laguna P, Galvis OL, Loy V, Mason MD, Mead GM, Mueller R, Nichols C, Nicolai N, Oliver T, Ondrus D, Oosterhof GO, Ares LP, Pizzocaro G, Pont J, Pottek T, Powles T, Rick O, Rosti G, Salvioni R, Scheiderbauer J, Schmelz HU, Schmidberger H, Schmoll HJ, Schrader M, Sedlmayer F, Skakkebaek NE, Sohaib A, Tjulandin S, Warde P, Weinknecht S, Weissbach L, Wittekind C, Winter E, Wood L and von der Maase H (2008). European consensus conference on diagnosis and treatment of germ cell cancer: a report of the second meeting of the European Germ Cell Cancer Consensus group (EGCCCG): part I. *Eur Urol* 53(3):478-496.
- 22 Dry SM and Renshaw AA (1999). Extratesticular extension of germ cell tumors preferentially occurs at the hilum. *Am J Clin Pathol* 111(4):534-538.
- 23 Verrill CL, Yilmaz A, Srigley JR, Amin MB, Compérat E, Egevad L, Ulbright TM, Tickoo SK, Berney DM, Epstein JI, Members of the ISUP Testicular Tumor Panel. Reporting and staging of testicular germ cell tumors. The International Society of Urological Pathology (ISUP) testicular cancer consultation conference recommendations. *Am J Surg Path* 41(6)e22-e32.
- 24 Ernst DS, Brasher P, Venner PM, Czaykowski P, Moore MJ, Reyno L, Winquist E, Segal R and Hao D (2005). Compliance and outcome of patients with stage 1 non-seminomatous germ cell tumors (NSGCT) managed with surveillance programs in seven Canadian centres. *Can J Urol* 12(2):2575-2580.
- 25 Heinzelbecker J, Gross-Weege M, Weiss C, Horner C, Trunk MJ, Erben P, Haecker A and Bolenz C (2014). Microvascular invasion of testicular nonseminomatous germ cell tumors: implications of separate evaluation of lymphatic and blood vessels. *J Urol* 192(2):593-599.
- 26 Horwich A, Alsanjari N, A'Hern R, Nicholls J, Dearnaley DP and Fisher C (1992). Surveillance following orchidectomy for stage I testicular seminoma. *Br J Cancer* 65(5):775-778.

- 27 Daugaard G, Gundgaard MG, Mortensen MS, Agerbaek M, Holm NV, Rorth MR, von der Maase H, Jarle Christensen I and Lauritsen J (2015). Surgery After Relapse in Stage I Nonseminomatous Testicular Cancer. *J Clin Oncol* 33(20):2322.
- 28 Kollmannsberger C, Tandstad T, Bedard PL, Cohn-Cedermark G, Chung PW, Jewett MA, Powles T, Warde PR, Daneshmand S, Protheroe A, Tyldesley S, Black PC, Chi K, So AI, Moore MJ and Nichols CR (2015). Patterns of relapse in patients with clinical stage I testicular cancer managed with active surveillance. *J Clin Oncol* 33(1):51-57.
- 29 Fossa SD, Jacobsen AB, Aass N, Heilo A, Stenwig AE, Kummen O, Johannessen NB, Waaler G, Ogreid P, Borge L and et al. (1994). How safe is surveillance in patients with histologically low-risk non-seminomatous testicular cancer in a geographically extended country with limited computerised tomographic resources? *Br J Cancer* 70(6):1156-1160.
- 30 Colls BM, Harvey VJ, Skelton L, Frampton CM, Thompson PI, Bennett M, Perez DJ, Dady PJ, Forgeson GV and Kennedy IC (1999). Late results of surveillance of clinical stage I nonseminoma germ cell testicular tumours: 17 years' experience in a national study in New Zealand. *BJU Int* 83(1):76-82.
- 31 Alexandre J, Fizazi K, Mahe C, Culine S, Droz JP, Theodore C and Terrier-Lacombe MJ (2001). Stage I non-seminomatous germ-cell tumours of the testis: identification of a subgroup of patients with a very low risk of relapse. *Eur J Cancer* 37(5):576-582.
- 32 Wishnow KI, Johnson DE, Swanson DA, Tenney DM, Babaian RJ, Dunphy CH, Ayala AG, Ro JY and von Eschenbach AC (1989). Identifying patients with low-risk clinical stage I nonseminomatous testicular tumors who should be treated by surveillance. *Urology* 34(6):339-343.
- 33 Rutgers JL and Scully RE (1987). Pathology of the testis in intersex syndromes. *Semin Diagn Pathol* 4(4):275-291.
- 34 Wallace TM and Levin HS (1990). Mixed gonadal dysgenesis. A review of 15 patients reporting single cases of malignant intratubular germ cell neoplasia of the testis, endometrial adenocarcinoma, and a complex vascular anomaly. *Arch Pathol Lab Med* 114(7):679-688.
- 35 Ulbright TM, Tickoo SK, Berney DM and Srigley JR (2014). Best practices recommendations in the application of immunohistochemistry in testicular tumors: report from the International Society of Urological Pathology consensus conference. *Am J Surg Pathol* 38(8):e50-59.
- ³⁶ Zhang C, Berney DM, Hirsch MS, Cheng L and Ulbright TM (2013). Evidence supporting the existence of benign teratomas of the postpubertal testis: a clinical, histopathologic, and molecular genetic analysis of 25 cases. *Am J Surg Pathol* 37(6):827-835.