Sponsored by	Carcinomas of the Hypopharynx,			
AAOMP	Larynx and Trachea			
NASHNP Andread Void Skultures Hendroy	Histopathology	Reporting G	uide	
Family/Last name		Date of birth	DD – MM – YYYY	
Given name(s)				
Patient identifiers	Date of re	equest	Accession/Laboratory number	
	DD -	MM – YYYY		
Elements in black text are CORE. Element	nts in grey text are NON-CORE.		SCOPE OF THIS DATASET	
NEOADJUVANT THERAPY (Note 1) Information not provided Not administered Administered, specify type Chemotherapy Radiotherapy Targeted therapy, specify if and 			xcision ngectomy ngectomy	
OPERATIVE PROCEDURE (select all that Not specified Biopsy (excisional, incisional), specified Resection, specify	cify	CIMEN DIMENSIONS	6 (Note 4) mm	
Neck (lymph node) dissection*, sp	pecify			
 Other, specify * If a neck dissection is submitted, to dataset is used to record the information 	then a separate	MOUR SITE (select all the control of the assessed) Cannot be assessed No macroscopically via Trachea Left Midline		
SPECIMENS SUBMITTED (select all that Not specified Trachea Hypopharynx Laryngopharyngectomy Other, specify	apply) (Note 3)	Hypopharynx Left Midline Piriform si Postcricoic Pharyngea Other, spe	l I wall (posterior and/or lateral)	

Larynx, supraglottis Left Right Midline Laterality not specified Epiglottis Lingual aspect Laryngeal aspect Laryngeal aspect Aryepiglottic fold Arytenoid False vocal cord/fold Ventricle Larynx, glottis Left Right Midline Laterality not specified Order True vocal cord/fold Anterior commissure Posterior commissure Posterior commissure Left Right Midline Laterality not specified	 HISTOLOGICAL TUMOUR TYPE (select all that apply) (Note 7) (Value list from the World Health Organization Classification of Head and Neck Tumours (2017)) Squamous cell carcinoma, conventional type Squamous cell carcinoma, variant types Adenosquamous carcinoma Basaloid squamous cell carcinoma Papillary squamous cell carcinoma Spindle cell squamous cell carcinoma Verrucous squamous cell carcinoma Verrucous squamous cell carcinoma Verrucous squamous cell carcinoma Well differentiated neuroendocrine carcinoma Moderately differentiated neuroendocrine carcinoma Small cell neuroendocrine carcinoma Large cell neuroendocrine carcinoma, squamous or adenosquamous component Carcinomas of Minor Salivary Glands Adenoid cystic carcinoma, specify grade
Other, specify including laterality	Mucoepidermoid carcinoma, <i>specify grade</i>
TUMOUR FOCALITY Unifocal Unifocal, specify number of tumours in specimen Cannot be assessed, specify	Other, specify Other, specify HISTOLOGICAL TUMOUR GRADE (Note 8) Not applicable GX: Cannot be assessed G1: Well differentiated G2: Moderately differentiated G3: Poorly differentiated Other, specify
TUMOUR DIMENSIONS (Note 6) Maximum tumour dimension (largest tumour) mm Additional dimensions (largest tumour) mm x mm Cannot be assessed, specify	EXTENT OF INVASION (select all that apply) (Note 9) Larynx Not identified Involves mucosa Involves paraglottic space Partial thickness invasion of cartilage Full thickness invasion of cartilage Tumour thickness mm Hypopharynx Tissue layers involved, specify Tumour thickness

PATTERN OF INVASIVE FRONT (Note 10) (<i>Resection specimens only, not applicable to biopsies</i>) Cohesive Non-cohesive	COEXISTENT PATHOLOGY (select all that apply) (Note 14) None identified Necrotizing sialometaplasia Infection, specify
PERINEURAL INVASION (Note 11)	Dysplasia, <i>specify type and grade</i>
Not identified Present Cannot be assessed, specify	Hyperplasia, <i>specify</i>
	Other, <i>specify</i>
LYMPHOVASCULAR INVASION (Note 12) Not identified Present Cannot be assessed, specify 	
	ANCILLARY STUDIES (Note 15)
MARGIN STATUS (Note 13) Invasive carcinoma Involved Specify margin(s), if possible	 Not performed Performed, <i>specify</i>
Not involved	
Distance from closest margin mm	
Distance not assessable	PATHOLOGICAL STAGING (UICC TNM 8th edition) ^{##} (Note 16)
Specify closest margin, if possible	TNM Descriptors (only if applicable) (select all that apply) m - multiple primary tumours r - recurrent y - post-therapy
Carcinoma in situ/high-grade dysplasia** Involved Specify margin(s), if possible	Primary tumour (pT)*** TX Primary tumour cannot be assessed Tis Carcinoma in situ
	Primary tumour: Hypopharynx
	 T1 Tumour limited to one subsite of hypopharynx and/or 2 cm or less in greatest dimension
Not involved Distance from closest margin mm	T2 Tumour invades more than one subsite of hypopharynx or an adjacent site, or measures more than 2 cm but not more than 4 cm in
O Distance not assessable	greatest dimension without fixation of hemilarynx T3 Tumour more than 4 cm in greatest dimension,
Specify closest margin, if possible	or with fixation of hemilarynx or extension to oesophageal mucosa
Cannot be assessed, <i>specify</i>	T4a Moderately advanced local disease Tumour invades any of the following: thyroid/ cricoid cartilage, hyoid bone, thyroid gland, oesophagus, or central compartment soft tissue [#]
	T4b Very advanced local disease Tumour invades prevertebral fascia, encases carotid artery, or invades mediastinal structures
** High-grade dysplasia is synonymous with moderate/ severe dysplasia.	*** Note that the results of lymph node/neck dissection are derived from a separate dataset.
	# Central compartment soft tissue includes prelaryngeal strap muscles and subcutaneous fat.

Primary tumour: Supraglottis

- T1 Tumour limited to one subsite of supraglottis with normal vocal cord mobility
- T2 Tumour invades mucosa of more than one adjacent subsite of supraglottis or glottis or region outside the supraglottis (e.g. mucosa of base of tongue, vallecula, medial wall of piriform sinus) without fixation of the larynx
- T3 Tumour limited to larynx with vocal cord fixation and/or invades any of the following: postcricoid area, pre-epiglottic space, paraglottic space, and/or inner cortex of thyroid cartilage
- T4a Moderately advanced local disease Tumour invades through the thyroid cartilage and/ or invades tissues beyond the larynx e.g. trachea, soft tissues of neck including deep/extrinsic muscle of tongue (genioglossus, hyoglossus, palatoglossus and styloglossus), strap muscles, thyroid, or oesophagus
- T4b Very advanced local disease Tumour invades prevertebral space, encases carotid artery, or mediastinal structures

Primary tumour: Glottis

- T1 Tumour limited to the vocal cord(s) (may involve anterior or posterior commissure) with normal mobility
- T1a Tumour limited to one vocal cord
- T1b Tumour involves both vocal cords
- T2 Tumour extends to supraglottis and/or subglottis and/or with impaired vocal cord mobility
- T3 Tumour limited to the larynx with vocal cord fixation and/or invades paraglottic space, and/or inner cortex of the thyroid cartilage
- T4a Tumour invades through the outer cortex of the thyroid cartilage and/or invades tissues beyond the larynx e.g. trachea, soft tissues of neck including deep/extrinsic muscle of the tongue (genioglossus,hyoglossus, palatoglossus and styloglossus), strap muscles, thyroid, oesophagus
- T4b Tumour invades prevertebral space, encases carotid artery, or mediastinal structures

Primary tumour: Subglottis

- T1 Tumour limited to subglottis
- T2 Tumour extends to vocal cord(s) with normal or impaired mobility
- T3 Tumour limited to larynx with vocal cord fixation
- T4a Tumour invades cricoid or thyroid cartilage and/ or invades tissues beyond the larynx e.g. trachea, soft tissues of neck including deep/extrinsic muscles of tongue (genioglossus,hyoglossus, palatoglossus and styloglossus), strap muscles, thyroid, oesophagus
- T4b Tumour invades prevertebral space, encases carotid artery, or mediastinal structures
- ## Reproduced with permission. Source: UICC TNM Classification of Malignant Tumours, 8th Edition, eds James D. Brierley, Mary K. Gospodarowicz, Christian Wittekind. 2017, Publisher Wiley-Blackwell.

Scope

The dataset has been developed for the reporting of resection and biopsy specimens of mucosal malignancies of the larynx, hypopharynx and trachea. The protocol applies to all invasive carcinomas of the larynx, hypopharynx and trachea (including the supraglottis, glottis, and subglottis). Salivary-type malignancies arising from mucosal glands of the hypopharynx and larynx should be recorded in this dataset; the paucity of prognostic or predictive data suggest that tumour type and grade (as described in the International Collaboration on Cancer Reporting (ICCR) *Carcinomas of the major salivary glands dataset*¹), size and margin status should be recorded. Mucosal melanoma is presented in a separate dataset. Lymphomas and sarcomas are not included. Malignancies arising at other sites in the head and neck region, and neck dissections and nodal excisions are dealt with in separate datasets which may be used, as appropriate, in conjunction with this dataset.

Where more than one anatomically or histologically distinct primary tumours occur, a separate dataset should be completed for each tumour.

TRACHEAL CARCINOMAS

Tracheal malignancies are rare and represented in the literature as single case reports and small series of cases. Most reports describe squamous cell carcinomas and carcinomas arising from the salivary glands.²⁻⁶ Too few cases are reported to analyse prognostic or predictive data and there is no TNM classification for tracheal malignancies under either the Union for International Cancer Control (UICC) or American Joint Committee on Cancer (AJCC) systems.

Pragmatically, this dataset suggests that the data from squamous cell carcinomas are recorded using the hypopharyngeal carcinoma dataset as a template. In particular, tumour size (maximum diameter) and depth of invasion should be recorded.

Note 1 - Neoadjuvant therapy (Non-core)

Reason/Evidentiary Support

Information from the surgeon about the use of neoadjuvant therapy will help the pathologist interpret correctly the histologic findings. While the extent of tumour necrosis or post-therapy fibrosis are not currently used as an important guide to management for most types of laryngeal cancer, it is good practice to document the effects of previous treatment as part of a free text report. Pragmatically, an estimate of the amount (% tumour volume) of necrosis or fibrosis can be provided as free text.

Note 2 - Operative procedure (Core)

Reason/Evidentiary Support

The nature of the operative procedure will influence the required level of detail in the pathological report. Diagnostic/incisional biopsies will usually generate a limited set of data items compared to excision/resection specimens and, for example, the status of resection margins does not require detailed consideration for diagnostic biopsies except for very small carcinomas where the entire cancer may be present in the diagnostic specimen.

1 Back

Note 3 - Specimens submitted (Core)

Reason/Evidentiary Support^{7,8}

The pathologist needs to be informed about the nature of surgery (type of specimen) so that their description and dissection are focused on selecting appropriate tissues to guide accurate cancer staging.

The following commentary is intended to assist pathologists to understand the complex anatomy of the larynx and related structures. Anatomical sites and tissue compartments of the larynx are shown in Figures 1 and 2.

The **supraglottis** includes the epiglottis, aryepiglottic fold (laryngeal aspect), arytenoid, ventricular bands (false cords) and laryngeal ventricles.

The **glottis** extends from the ventricle to approximately 1.0 cm below the free level of the true vocal cord and includes the vocal cords, anterior commissure and posterior commissure.

The **subglottis** extends from approximately 1.0 cm below the level of the true vocal cord to the inferior rim of the cricoid cartilage.

Note that transglottic carcinomas cross the ventricles in a vertical direction arising in either the glottic and/or supraglottic larynx.

The **hypopharynx** is the part of the pharynx extending from the plane of the superior border of the hyoid bone (or floor of the vallecula) to the plane corresponding to the lower border of the cricoid cartilage. The contents of the hypopharynx include:

- left and right piriform sinuses which expand bilaterally and forward around the sides of the larynx and lie between the larynx and the thyroid cartilage
- lateral and posterior hypopharyngeal walls
- postcricoid region extending from the level of the arytenoid cartilages to the inferior border of the cricoid cartilage.

The **paraglottic space** is a potential space antero-lateral and deep to the ventricles and saccules, and filled with adipose tissue and connective tissue (Figure 1). It is bounded by the conus elasticus

inferiorly, the thyroid cartilage laterally, the quadrangular membrane medially, and the piriform sinus posteriorly.

The **pre-epiglottic space** is anterior to the base of the epiglottis and filled with adipose tissue and connective tissue (Figure 2); it is triangular in shape and is bounded by the thyroid cartilage and thyrohyoid membrane anteriorly, the epiglottis and thyroepiglottic ligament posteriorly, and the hyoepiglottic ligament at its base (Figures 1 and 2).

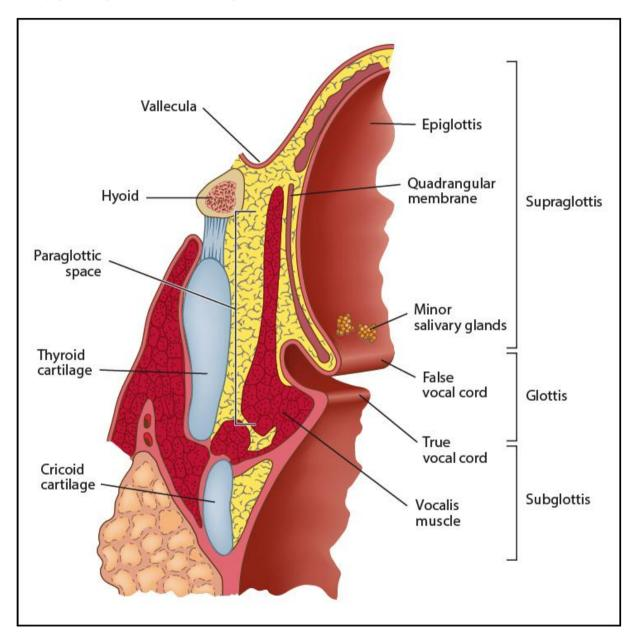

Figure 1. Coronal section through the larynx to show the main structures and paraglottic space

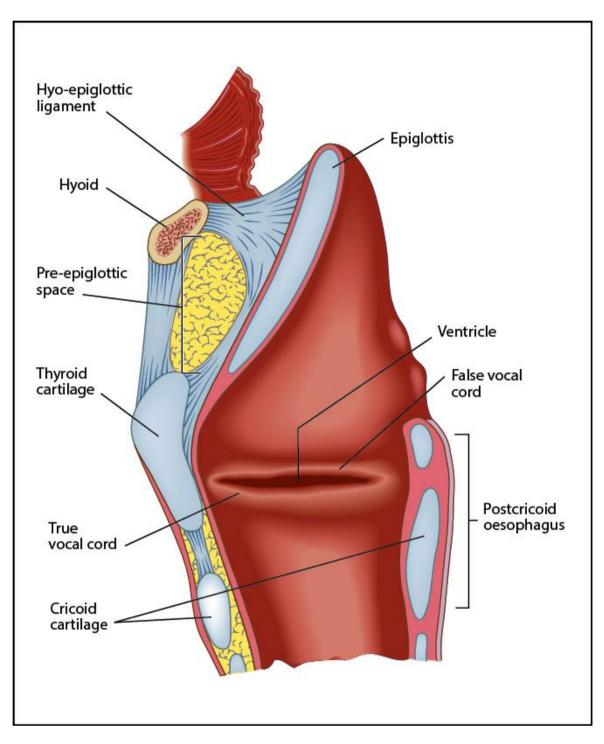

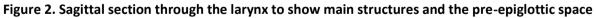

Note 4 - Specimen dimensions (Core and non-core)

Reason/Evidentiary Support

The size of a resection specimen is useful as it places the size of the tumour into the operative context. In those rare instances where specimens may be mislabelled, the size of the tissue may help to resolve any discrepancies.

1 Back

Note 5 - Tumour site (Core)

Reason/Evidentiary Support⁹

Accurate documentation of the laterality and site of the specimen and tumour avoids errors in the delivery of therapy. The site of the primary tumour is a key determinant in clinicopathological staging systems for hypopharynx and larynx.

For carcinomas that involve more than one site, the principal site of involvement should be recorded and coded; this may not be the site of origin. If required, the involvement of associated sites can be noted to help in later data analysis. Sites and subsites should be recorded according to the UICC nomenclature.¹⁰

1 Back

Note 6 - Tumour dimensions (Core and Non-core)

Reason/Evidentiary Support^{10,11}

The macroscopic diameter (in millimetres) should be used unless the histological extent is greater than macroscopically apparent, in which case the microscopic dimension is used. As for other tissues, measurements are made pragmatically, acknowledging distortion of tissues by fixation and processing.

For larynx, several sites rely on the presence or absence of vocal cord mobility to determine T stage; in these circumstances, only a provisional pT stage can be offered (at least pT1a, for example).

Note 7 - Histological tumour type (Core)

Reason/Evidentiary Support^{9,12-14}

Histopathological type is important for cancer registration and prognosis, with strength of evidence varying for different types. Verrucous and papillary carcinomas tend to have a good prognosis while, adenosquamous carcinomas have a worse prognosis than conventional and spindle cell carcinomas. For most of the variants of squamous cell carcinoma, surgery with adequate margins is the main treatment. In some tumours, such as large cell neuroendocrine carcinomas, a combination of irradiation and chemotherapy is indicated.

All tumours of the hypopharynx, larynx and trachea should be given a type based on the most recent edition of the World Health Organization (WHO) Classification of Head and Neck Tumours.⁹

WHO classification of tumours of the hypopharynx, larynx and trachea^{a9}

Descriptor	ICD-O
	codes
Malignant surface epithelial tumours	
Conventional squamous cell carcinoma	8070/3
Verrucous squamous cell carcinoma	8051/3
Basaloid squamous cell carcinoma	8083/3
Papillary squamous cell carcinoma	8052/3
Spindle cell squamous carcinoma	8074/3
Adenosquamous carcinoma	8560/3
Lymphoepithelial carcinoma	8082/3
Neuroendocrine tumours	
Well-differentiated neuroendocrine carcinoma	8240/3
Moderately differentiated neuroendocrine carcinoma	8249/3
Poorly differentiated neuroendocrine carcinoma	
Small cell neuroendocrine carcinoma	8041/3
Large cell neuroendocrine carcinoma	8013/3

a The morphology codes are from the International Classification of Diseases for Oncology (ICD-O). Behaviour is coded /0 for benign tumours; /1 for unspecified, borderline, or uncertain behaviour; /2 for carcinoma in situ and grade III intraepithelial neoplasia; and /3 for malignant tumours.

For salivary-type tumour arising from mucosal glands, please refer to the *ICCR Carcinomas of the major* salivary glands dataset¹ for descriptors and ICD-O codes.

© WHO/International Agency for Research on Cancer (IARC). Reproduced with permission



Note 8 - Histological tumour grade (Core)

Reason/Evidentiary Support^{9,15-20}

Although human papillomavirus (HPV)-associated carcinomas arising in the oropharynx are graded differently from conventional (non-HPV) carcinomas (see ICCR *Carcinomas of the nasopharynx and oropharynx* dataset²¹), there is insufficient evidence to justify this approach in the hypopharynx and larynx. The recommendation is that HPV assessment should not be performed except for basaloid carcinomas. The conventional grading system for classical squamous cell carcinomas should be used for all tumours at these sites.

Grading is based on the degree of resemblance of the carcinoma to the normal epithelium and follows the descriptions in the WHO classification. The most aggressive area is graded as well, moderately or poorly differentiated. This system is widely used and prognostically useful, even though it suffers from inter-observer variability and sampling problems. While most squamous cell carcinomas will be well differentiated, it is important for prognostication to separate tumours based on differentiation. Where a tumour has a varied appearance, then the highest grade (poorest differentiation) is recorded as a core data item, while the predominant pattern may be recorded as non-core data.

Squamous cell carcinoma variants (basaloid, adenosquamous, spindle cell) are considered to have intrinsic biological potential and are not graded.

For the grading of salivary-type tumour arising from mucosal glands, please refer to the *ICCR Carcinomas of the major salivary glands* dataset¹ for descriptors.

1 Back

Note 9 - Extent of invasion (Core and Non-core)

Reason/Evidentiary Support^{7,10,11,22}

In the larynx, the invasion of tissue compartments deep to the mucosa is important for staging. The important tissues for staging purposes are the paraglottic space, the pre-epiglottic space and the thyroid and cricoid cartilages. One of the points of distinction between T3 and T4a carcinomas is whether cartilage invasion is minor (partial) or full thickness. The absolute tumour thickness is non-core for larynx and hypopharynx.

1 Back

Note 10 - Pattern of invasive front (Non-core)

Reason/Evidentiary Support^{15,23}

The pattern of invasion by the carcinoma at its deep margin is of proven prognostic value for oral and oropharyngeal carcinomas and there is limited evidence that a similar approach may be of value

to predict nodal metastasis for hypopharyngeal and laryngeal carcinomas. Note that the response for this data item is based on the most complex ('worst') area of the carcinoma. The pattern of invasion is included as a non-core data item as many head and neck pathologists include this in their personal descriptive assessment of carcinomas at all sites, and it is convenient to use it for larynx and pharynx as well, for consistency with national dataset, even though this is not supported by robust evidence of clinical impact.

1 Back

Note 11 - Perineural invasion (Core)

Reason/Evidentiary Support^{20,23-28}

The presence or absence of perineural invasion should be recorded, regardless of the size of the nerve. Invasion of the perineural plane is a predictor of local recurrence and nodal metastasis and may prompt consideration of adjuvant chemoradiotherapy.

The perineural plane is a potential space between the bundles of axons and the perineurium; the presence of carcinoma around a nerve (external to the perineurium) is not regarded as perineural invasion. There is some evidence that extratumoural perineural invasion is of more importance than intratumoural perineural invasion but this requires confirmation. For this dataset, either intratumoural or extratumoural invasion is regarded as a positive finding.

1 Back

Note 12 - Lymphovascular invasion (Core)

Reason/Evidentiary Support^{29,30}

Lymphovascular invasion is a relatively weak predictor of nodal metastasis.

The presence of carcinoma cells within an endothelial-lined space is the essential criterion and should be distinguished from retraction artefact. It is not necessary to distinguish between small lymphatics and venous channels.

Note 13 - Margin status (Core)

Reason/Evidentiary Support³¹⁻⁴²

Margin status is a predictor of local recurrence and may require consideration of adjuvant therapy. The status of the surgical resection margin should include assessment of both invasive and in situ carcinoma.

A positive margin is one in which the carcinoma is present at the margin while the definition of a 'close margin' varies between published series, typically being regarded as between 3 and 5 mm. For laser resections of glottic carcinomas even 1 mm may be adequate due to the thermal damage of tissue at the margin. It is recommended that the distance from in situ or invasive carcinoma to the closest margin is recorded, if assessable. Note that comment on the deep resection margin of a laryngectomy specimen may be inapplicable unless the tumour extends close to the base of tongue or into the soft tissues of the neck.

1 Back

Note 14 - Coexistent pathology (Non-core)

This is a non-core data item to provide the pathologist with the flexibility to record any other diseases that potential impact on clinical management, such as infections.

1 Back

Note 15 - Ancillary studies (Non-core)

Reason/Evidentiary Support

This is a non-core data item that is intended to allow pathologists to record the use of additional investigations, particular molecular testing, the prognostic and predictive significance of which is uncertain.

The literature recognises that a very few HPV associated carcinomas may occur in the hypopharynx and larynx, but prognostic relevance is uncertain.⁴³

1 Back

Note 16 - Pathological staging (Core)

Reason/Evidentiary Support

By AJCC/UICC convention, the designation "T" refers to a primary tumour that has not been previously treated. The symbol "p" refers to the pathologic classification of the TNM, as opposed to the clinical classification, and is based on gross and microscopic examination. pT entails a resection

of the primary tumour or biopsy adequate to evaluate the highest pT category, pN entails removal of nodes adequate to validate lymph node metastasis, and pM implies microscopic examination of distant lesions. Clinical classification (cTNM) is usually carried out by the referring physician before treatment during initial evaluation of the patient or when pathologic classification is not possible.

Pathologic staging is usually performed after surgical resection of the primary tumour. Pathologic staging depends on pathologic documentation of the anatomic extent of disease, whether or not the primary tumour has been completely removed. If a biopsied tumour is not resected for any reason (e.g. when technically unfeasible) and if the highest T and N categories or the M1 category of the tumour can be confirmed microscopically, the criteria for pathologic classification and staging have been satisfied without total removal of the primary cancer.

UICC TNM 8¹⁰

Primary Tumour: Subglottis

Note that the UICC and AJCC staging differs for T3/T4a subglottic carcinomas. In the AJCC system, T3 carcinomas include those limited to larynx with vocal cord fixation and/or invasion of paraglottic space and/or inner cortex of the thyroid cartilage.

Larynx:

Normal (T1) or impaired (T2) vocal cord mobility and vocal cord fixation (T3) may only be determined clinically.

TNM Descriptors

For identification of special cases of TNM or pTNM classifications, the "m" suffix and "y" and "r" prefixes are used. Although they do not affect the stage grouping, they indicate cases needing separate analysis.

The "m" suffix indicates the presence of multiple primary tumours in a single site and is recorded in parentheses: pT(m)NM.

The "y" prefix indicates those cases in which classification is performed during or following initial multimodality therapy (i.e. neoadjuvant chemotherapy, radiation therapy, or both chemotherapy and radiation therapy). The cTNM or pTNM category is identified by a "y" prefix. The ycTNM or ypTNM categorizes the extent of tumour actually present at the time of that examination. The "y" categorization is not an estimate of tumour prior to multimodality therapy (i.e. before initiation of neoadjuvant therapy).

The "r" prefix indicates a recurrent tumour when staged after a documented disease-free interval, and is identified by the "r" prefix: rTNM.

Additional Descriptors

Residual Tumour (R)

Tumour remaining in a patient after therapy with curative intent (e.g. surgical resection for cure) is categorized by a system known as R classification, shown below.

- RX Presence of residual tumour cannot be assessed
- R0 No residual tumour
- R1 Microscopic residual tumour
- R2 Macroscopic residual tumour

For the surgeon, the R classification may be useful to indicate the known or assumed status of the completeness of a surgical excision. For the pathologist, the R classification is relevant to the status of the margins of a surgical resection specimen. That is, tumour involving the resection margin on pathologic examination may be assumed to correspond to residual tumour in the patient and may be classified as macroscopic or microscopic according to the findings at the specimen margin(s).

1 Back

References

- 1 ICCR (International Collaboration on Cancer Reporting) *Carcinomas of the major salivary glands Histopathology Reporting Guide*. Available from: http://www.iccrcancer.org/datasets/published-datasets/head-neck (Accessed 13th September 2018).
- 2 Qi D, Feng L, Li J, Liu B and Zhang Q (2016). Primary adenoid cystic carcinoma of the trachea with thyroid invasion: a case report and literature review. *Onco Targets Ther* 9:6291-6296.
- 3 Qiu J, Lin W, Zhou ML, Zhou SH, Wang QY and Bao YY (2015). Primary small cell cancer of cervical trachea: a case report and literature review. *Int J Clin Exp Pathol* 8(6):7488-7493.
- 4 Huo Z, Meng Y, Wu H, Shen J, Bi Y, Luo Y, Cao J and Liang Z (2014). Adenoid cystic carcinoma of the tracheobronchial tree: clinicopathologic and immunohistochemical studies of 21 cases. *Int J Clin Exp Pathol* 7(11):7527-7535.
- 5 Junker K (2014). Pathology of tracheal tumors. *Thorac Surg Clin* 24(1):7-11.
- 6 Gaissert HA, Grillo HC, Shadmehr MB, Wright CD, Gokhale M, Wain JC and Mathisen DJ (2004). Long-term survival after resection of primary adenoid cystic and squamous cell carcinoma of the trachea and carina. *Ann Thorac Surg* 78(6):1889-1896; discussion 1896-1887.
- 7 Helliwell TR (2000). ACP Best Practice No 157. Guidelines for the laboratory handling of laryngectomy specimens. *J Clin Pathol* 53(3):171-176.
- 8 RCPA (The Royal College of Pathologists of Australasia). Macroscopic Cut-up Manual. Available from: http://www.rcpa.edu.au/Library/Practising-Pathology/Macroscopic-Cut-Up/Specimen/Head-and-neck/Larynx (Accessed 7th August 2017).

- 9 El-Naggar AK, Chan JKC, Grandis JR, Takata T, Slootweg PJ (eds) (2017). WHO Classification of Head and Neck Tumours (4th Edition). IARC, Lyon, France.
- 10 International Union against Cancer (UICC) (2016). TNM Classification of Malignant Tumours (8th Edition) [Incorporating corrections see https://www.uicc.org/sites/main/files/atoms/files/UICC%208th%20Edition%20Errata_25May201 8%20final.pdf]. Brierley JD, Gospodarowicz MK, Wittekind C (eds). New York: Wiley-Blackwell.
- 11 Amin MB, Edge S, Greene FL, Byrd DR, Brookland RK, Washington MK, Gershenwald JE, Compton CC, Hess KR, Sullivan DC, Jessup JM, Brierley JD, Gaspar LE, Schilsky RL, Balch CM, Winchester DP, Asare EA, Madera M, Gress DM, Meyer LR (eds) (2017). AJCC Cancer Staging Manual 8th ed. Springer, New York.
- 12 Wenig BM (2002). Squamous cell carcinoma of the upper aerodigestive tract: precursors and problematic variants. Mod Pathol 15(3):229-254.
- 13 Chute DJ and Stelow EB (2010). Cytology of head and neck squamous cell carcinoma variants. Diagn Cytopathol 38(1):65-80.
- 14 Lopez F, Williams MD, Cardesa A, Hunt JL, Strojan P, Rinaldo A, Nixon IJ, Rodrigo JP, Saba NF, Mendenhall WM, Quer M, Suarez C and Ferlito A (2017). How phenotype guides management of non-conventional squamous cell carcinomas of the larynx? Eur Arch Otorhinolaryngol. 74(7):2709-2726.
- 15 Jakobsson PA, Eneroth CM, Killander D, Moberger G and Martensson B (1973). Histologic classification and grading of malignancy in carcinoma of the larynx. Acta Radiol Ther Phys Biol 12(1):1-8.
- 16 Roland NJ, Caslin AW, Nash J and Stell PM (1992). Value of grading squamous cell carcinoma of the head and neck. Head Neck 14(3):224-229.
- 17 Kearsley JH and Thomas S (1993). Prognostic markers in cancers of the head and neck region. Anticancer Drugs 4(4):419-429.
- 18 Snow GB, Annyas AA, van Slooten EA, Bartelink H and Hart AA (1982). Prognostic factors of neck node metastasis. Clin Otolaryngol Allied Sci 7(3):185-192.
- 19 Henson DE (1988). The histological grading of neoplasms. Arch Pathol Lab Med 112(11):1091-1096.
- 20 Sethi S, Lu M, Kapke A, Benninger MS and Worsham MJ (2009). Patient and tumor factors at diagnosis in a multi-ethnic primary head and neck squamous cell carcinoma cohort. *J Surg Oncol* 99(2):104-108.

- 21 ICCR (International Collaboration on Cancer Reporting) *Carcinomas of the nasopharynx and oropharynx Histopathology Reporting Guide*. Available from: http://www.iccr-cancer.org/datasets/published-datasets/head-neck (Accessed 13th September 2018).
- 22 Alkureishi LW, Ross GL, Shoaib T, Soutar DS, Robertson AG, Sorensen JA, Thomsen J, Krogdahl A, Alvarez J, Barbier L, Santamaria J, Poli T, Sesenna E, Kovacs AF, Grunwald F, Barzan L, Sulfaro S and Alberti F (2008). Does tumor depth affect nodal upstaging in squamous cell carcinoma of the head and neck? *Laryngoscope* 118(4):629-634.
- 23 Brandwein-Gensler M, Smith RV, Wang B, Penner C, Theilken A, Broughel D, Schiff B, Owen RP, Smith J, Sarta C, Hebert T, Nason R, Ramer M, DeLacure M, Hirsch D, Myssiorek D, Heller K, Prystowsky M, Schlecht NF and Negassa A (2010). Validation of the histologic risk model in a new cohort of patients with head and neck squamous cell carcinoma. *Am J Surg Pathol* 34(5):676-688.
- 24 Fagan JJ, Collins B, Barnes L, D'Amico F, Myers EN and Johnson JT (1998). Perineural invasion in squamous cell carcinoma of the head and neck. *Arch Otolaryngol Head Neck Surg* 124(6):637-640.
- 25 Miller ME, Palla B, Chen Q, Elashoff DA, Abemayor E, St John MA and Lai CK (2012). A novel classification system for perineural invasion in noncutaneous head and neck squamous cell carcinoma: histologic subcategories and patient outcomes. *Am J Otolaryngol* 33(2):212-215.
- 26 Cooper JS, Pajak TF, Forastiere AA, Jacobs J, Campbell BH, Saxman SB, Kish JA, Kim HE, Cmelak AJ, Rotman M, Machtay M, Ensley JF, Chao KS, Schultz CJ, Lee N and Fu KK (2004). Postoperative concurrent radiotherapy and chemotherapy for high-risk squamous-cell carcinoma of the head and neck. *N Engl J Med* 350(19):1937-1944.
- 27 Bernier J, Domenge C, Ozsahin M, Matuszewska K, Lefebvre JL, Greiner RH, Giralt J, Maingon P, Rolland F, Bolla M, Cognetti F, Bourhis J, Kirkpatrick A and van Glabbeke M (2004). Postoperative irradiation with or without concomitant chemotherapy for locally advanced head and neck cancer. *N Engl J Med* 350(19):1945-1952.
- 28 Strojan P, Ferlito A, Langendijk JA and Silver CE (2012). Indications for radiotherapy after neck dissection. *Head Neck* 34(1):113-119.
- 29 Suzuki M, Suzuki T, Asai M, Ichimura K, Nibu K, Sugasawa M and Kaga K (2007). Clinicopathological factors related to cervical lymph node metastasis in a patient with carcinoma of the oral floor. Acta Otolaryngol Suppl(559):129-135.
- 30 Poleksic S and Kalwaic HJ (1978). Prognostic value of vascular invasion in squamous cell carcinoma of the head and neck. Plast Reconstr Surg 61(2):234-240.

- 31 Laramore GE, Scott CB, Schuller DE, Haselow RE, Ervin TJ, Wheeler R, al-Sarraf M, Gahbauer RA, Jacobs JR, Schwade JG and et al. (1993). Is a surgical resection leaving positive margins of benefit to the patient with locally advanced squamous cell carcinoma of the head and neck: a comparative study using the intergroup study 0034 and the Radiation Therapy Oncology Group head and neck database. *Int J Radiat Oncol Biol Phys* 27(5):1011-1016.
- 32 Zelefsky MJ, Harrison LB, Fass DE, Armstrong JG, Shah JP and Strong EW (1993). Postoperative radiation therapy for squamous cell carcinomas of the oral cavity and oropharynx: impact of therapy on patients with positive surgical margins. *Int J Radiat Oncol Biol Phys* 25(1):17-21.
- 33 Jacobs JR, Ahmad K, Casiano R, Schuller DE, Scott C, Laramore GE and al-Sarraf M (1993). Implications of positive surgical margins. *Laryngoscope* 103(1 Pt 1):64-68.
- 34 Slootweg PJ, Hordijk GJ, Schade Y, van Es RJ and Koole R (2002). Treatment failure and margin status in head and neck cancer. A critical view on the potential value of molecular pathology. *Oral Oncol* 38(5):500-503.
- 35 Bradley PJ, MacLennan K, Brakenhoff RH and Leemans CR (2007). Status of primary tumour surgical margins in squamous head and neck cancer: prognostic implications. *Curr Opin Otolaryngol Head Neck Surg* 15(2):74-81.
- 36 Laskar SG, Agarwal JP, Srinivas C and Dinshaw KA (2006). Radiotherapeutic management of locally advanced head and neck cancer. *Expert Rev Anticancer Ther* 6(3):405-417.
- 37 Langendijk JA, Ferlito A, Takes RP, Rodrigo JP, Suarez C, Strojan P, Haigentz M, Jr. and Rinaldo A (2010). Postoperative strategies after primary surgery for squamous cell carcinoma of the head and neck. *Oral Oncol* 46(8):577-585.
- 38 Hinni ML, Ferlito A, Brandwein-Gensler MS, Takes RP, Silver CE, Westra WH, Seethala RR, Rodrigo JP, Corry J, Bradford CR, Hunt JL, Strojan P, Devaney KO, Gnepp DR, Hartl DM, Kowalski LP, Rinaldo A and Barnes L (2013). Surgical margins in head and neck cancer: a contemporary review. *Head Neck* 35(9):1362-1370.
- 39 Brandwein-Gensler M, Teixeira MS, Lewis CM, Lee B, Rolnitzky L, Hille JJ, Genden E, Urken ML and Wang BY (2005). Oral squamous cell carcinoma: histologic risk assessment, but not margin status, is strongly predictive of local disease-free and overall survival. *Am J Surg Pathol* 29(2):167-178.
- 40 Alicandri-Ciufelli M, Bonali M, Piccinini A, Marra L, Ghidini A, Cunsolo EM, Maiorana A, Presutti L and Conte PF (2013). Surgical margins in head and neck squamous cell carcinoma: what is 'close'? *Eur Arch Otorhinolaryngol* 270(10):2603-2609.

- 41 Ansarin M, Santoro L, Cattaneo A, Massaro MA, Calabrese L, Giugliano G, Maffini F, Ostuni A and Chiesa F (2009). Laser surgery for early glottic cancer: impact of margin status on local control and organ preservation. *Arch Otolaryngol Head Neck Surg* 135(4):385-390.
- 42 Liao CT, Chang JT, Wang HM, Ng SH, Hsueh C, Lee LY, Lin CH, Chen IH, Huang SF, Cheng AJ and Yen TC (2008). Analysis of risk factors of predictive local tumor control in oral cavity cancer. *Ann Surg Oncol* 15(3):915-922.
- 43 Torrente MC, Rodrigo JP, Haigentz M, Jr., Dikkers FG, Rinaldo A, Takes RP, Olofsson J and Ferlito A (2011). Human papillomavirus infections in laryngeal cancer. *Head Neck* 33(4):581-586.